

1° 20/03/18

2° 09/02/18

3° 07/02/18

3° 22/02/18

Rat Bone-to-Tendon insertion: Histology



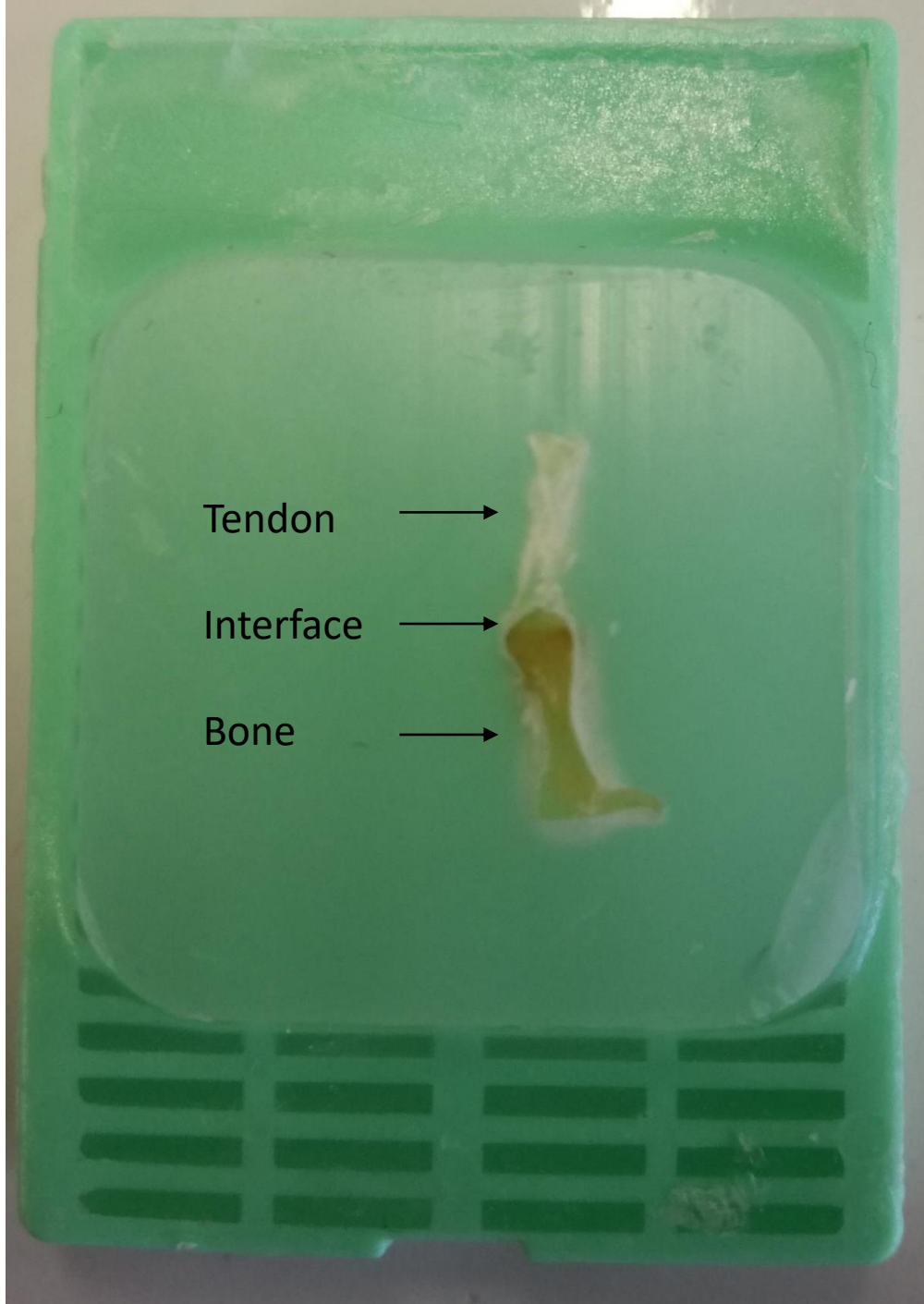

Tendon



Interface

Bone

20/03/18

N°1

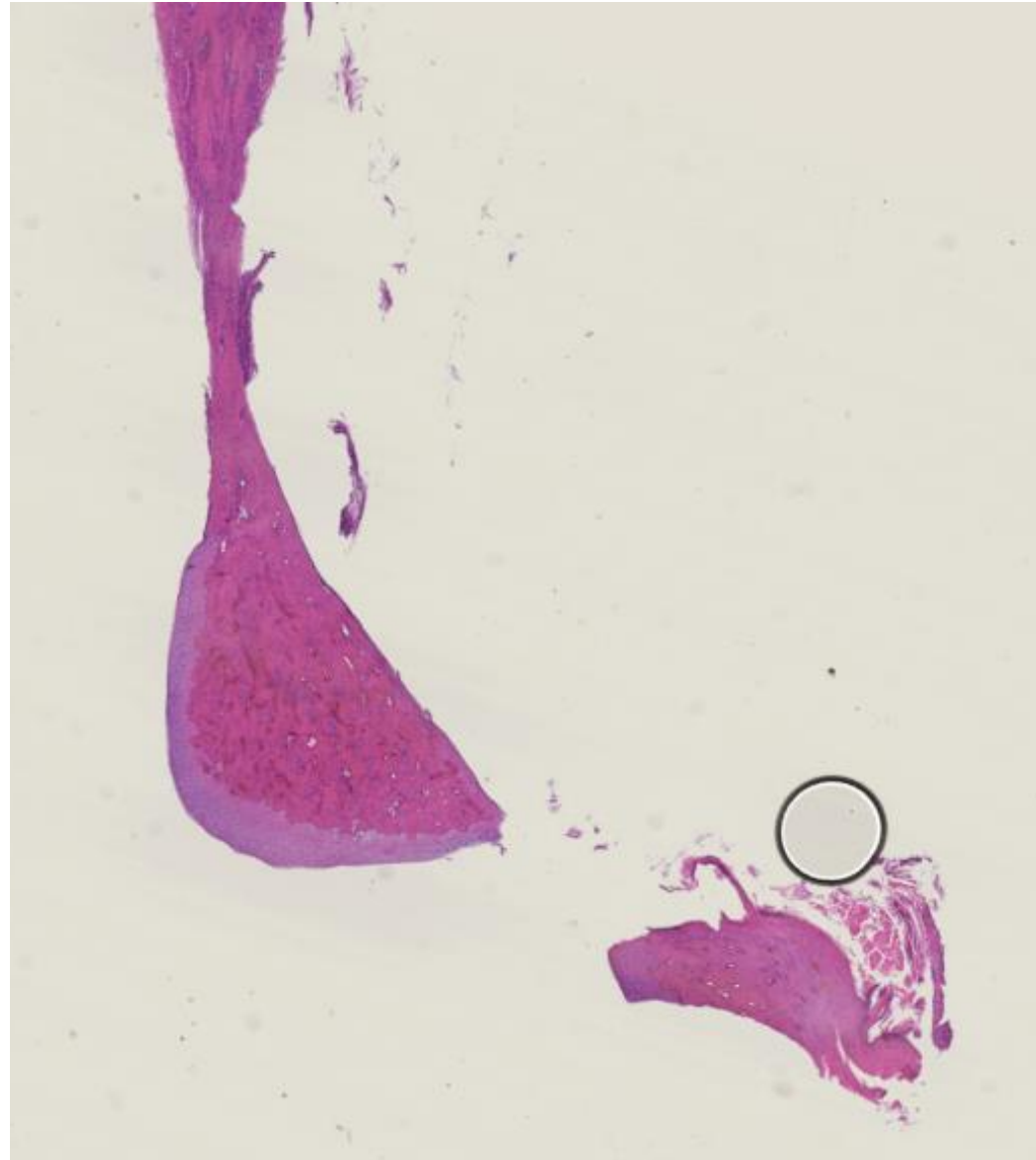

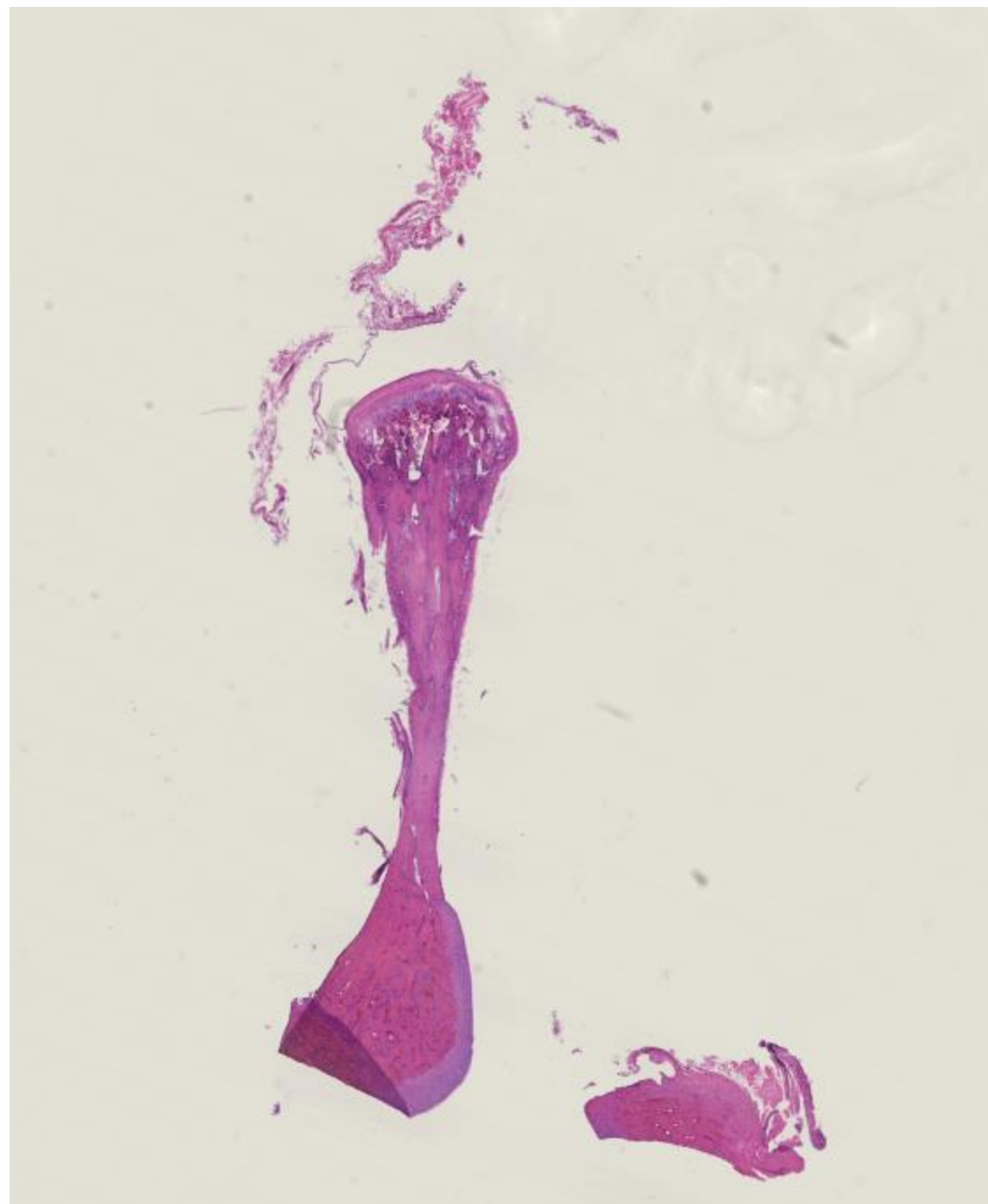

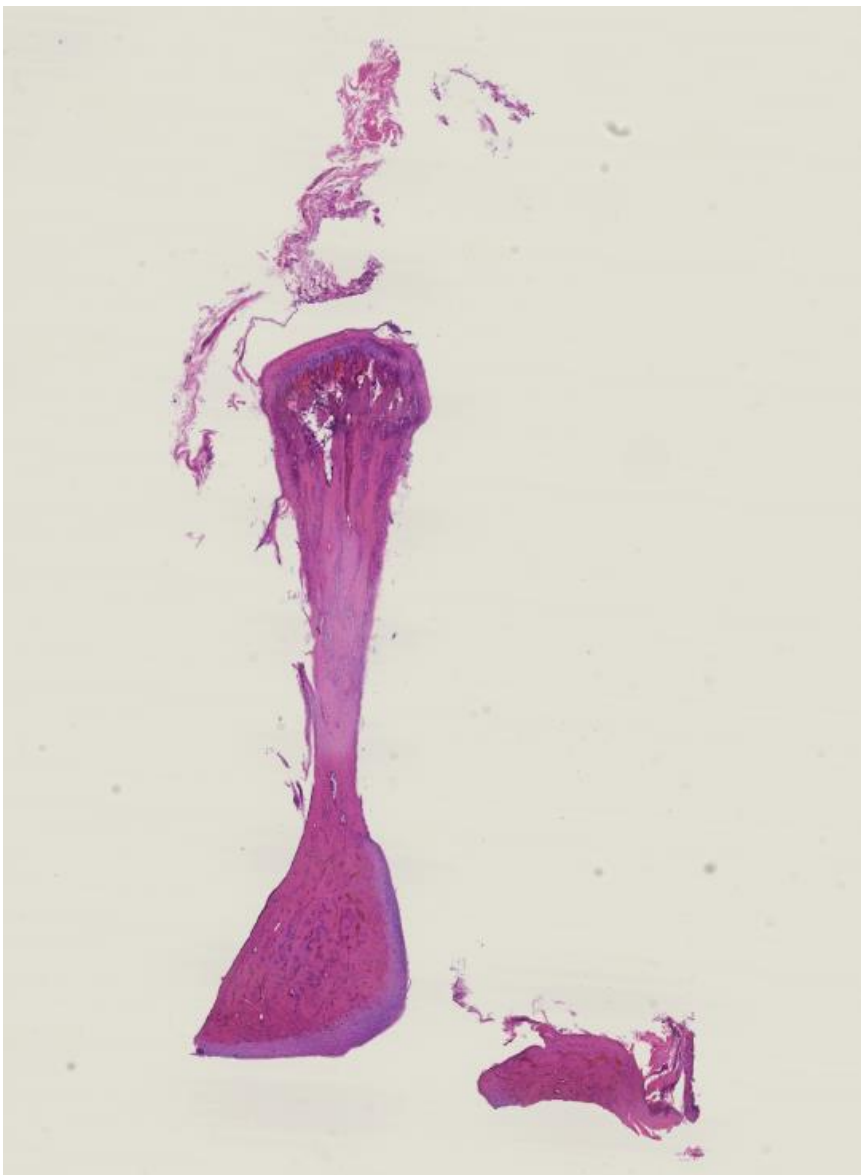

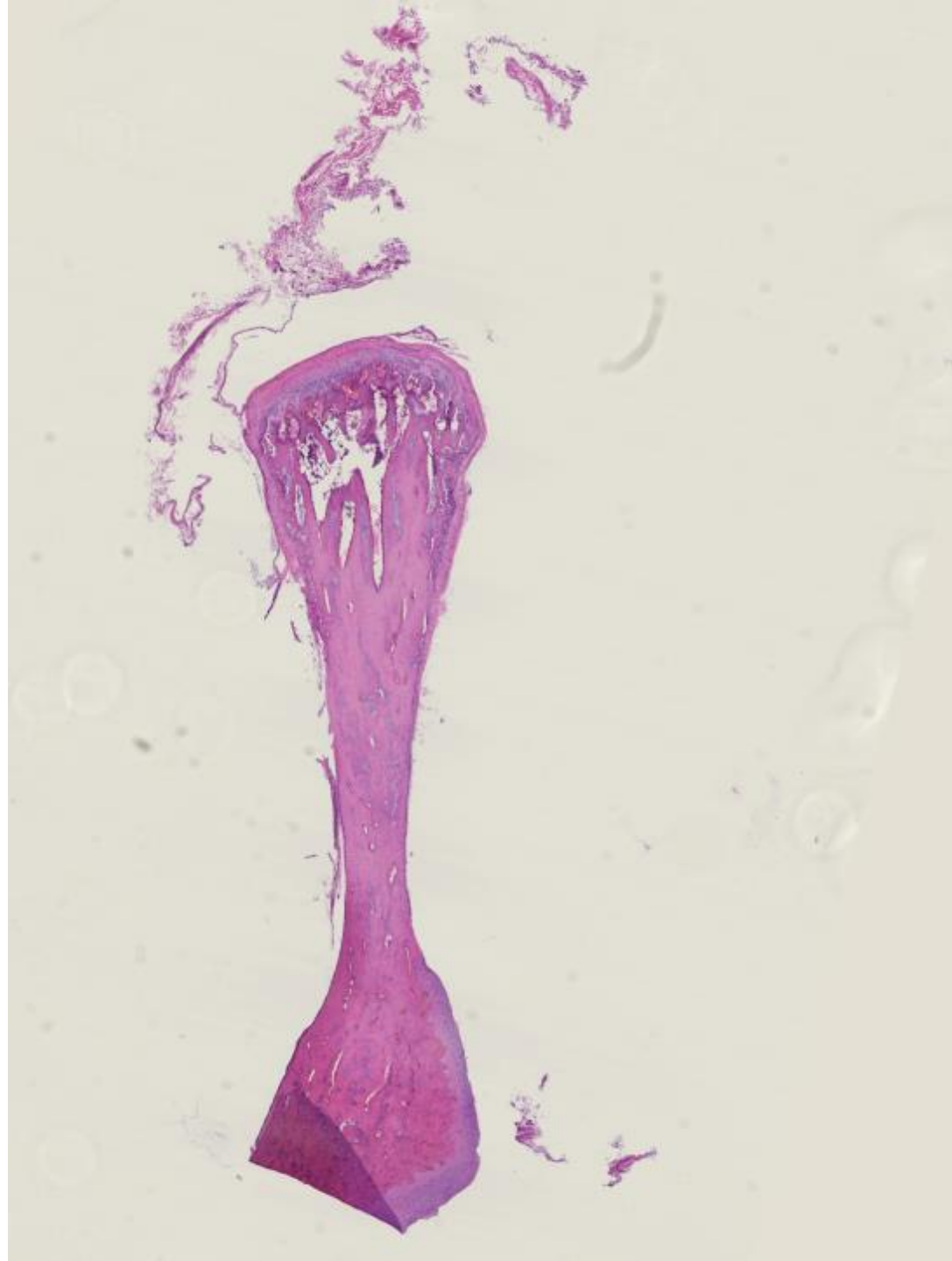

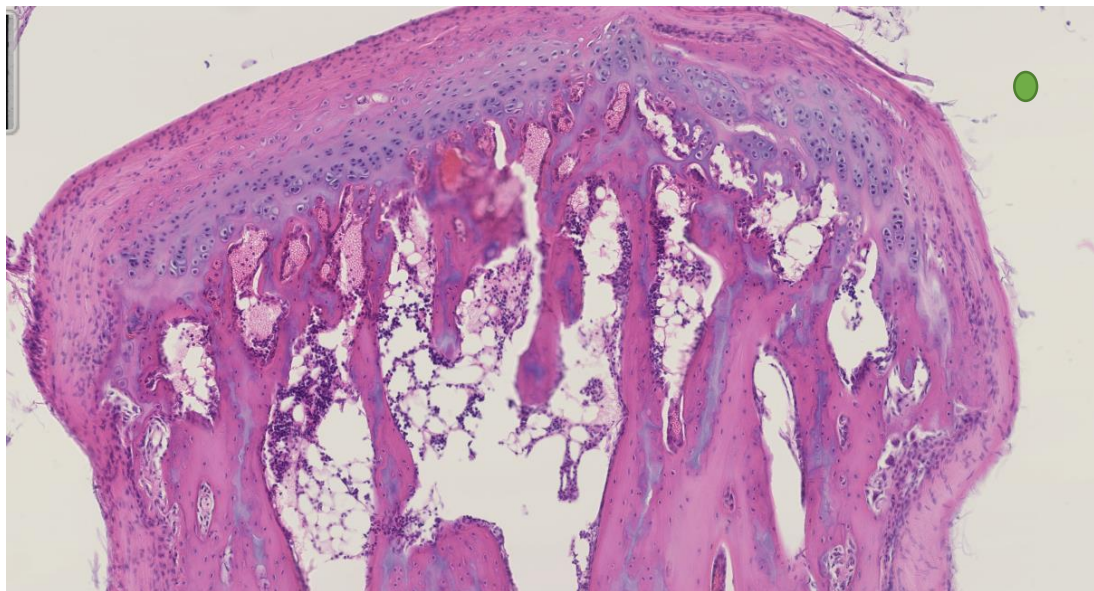

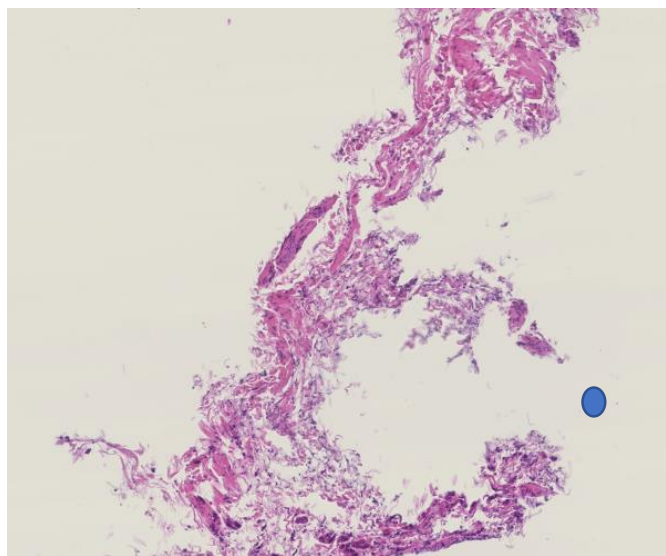

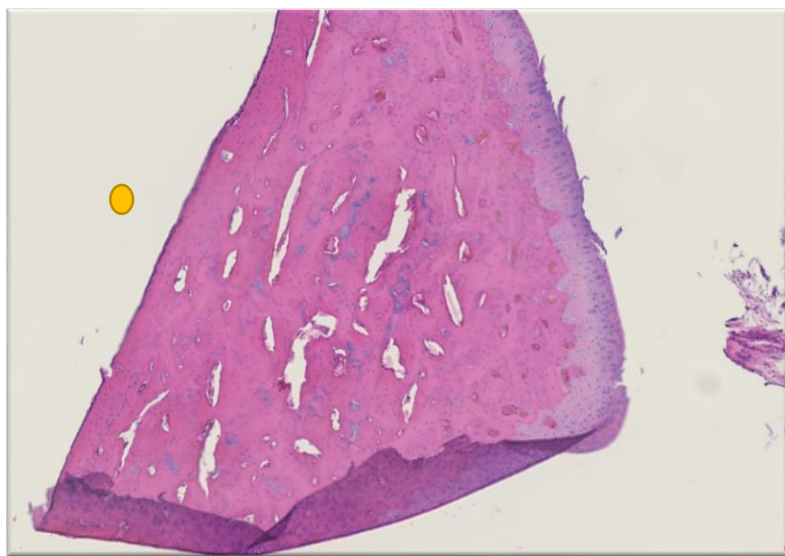

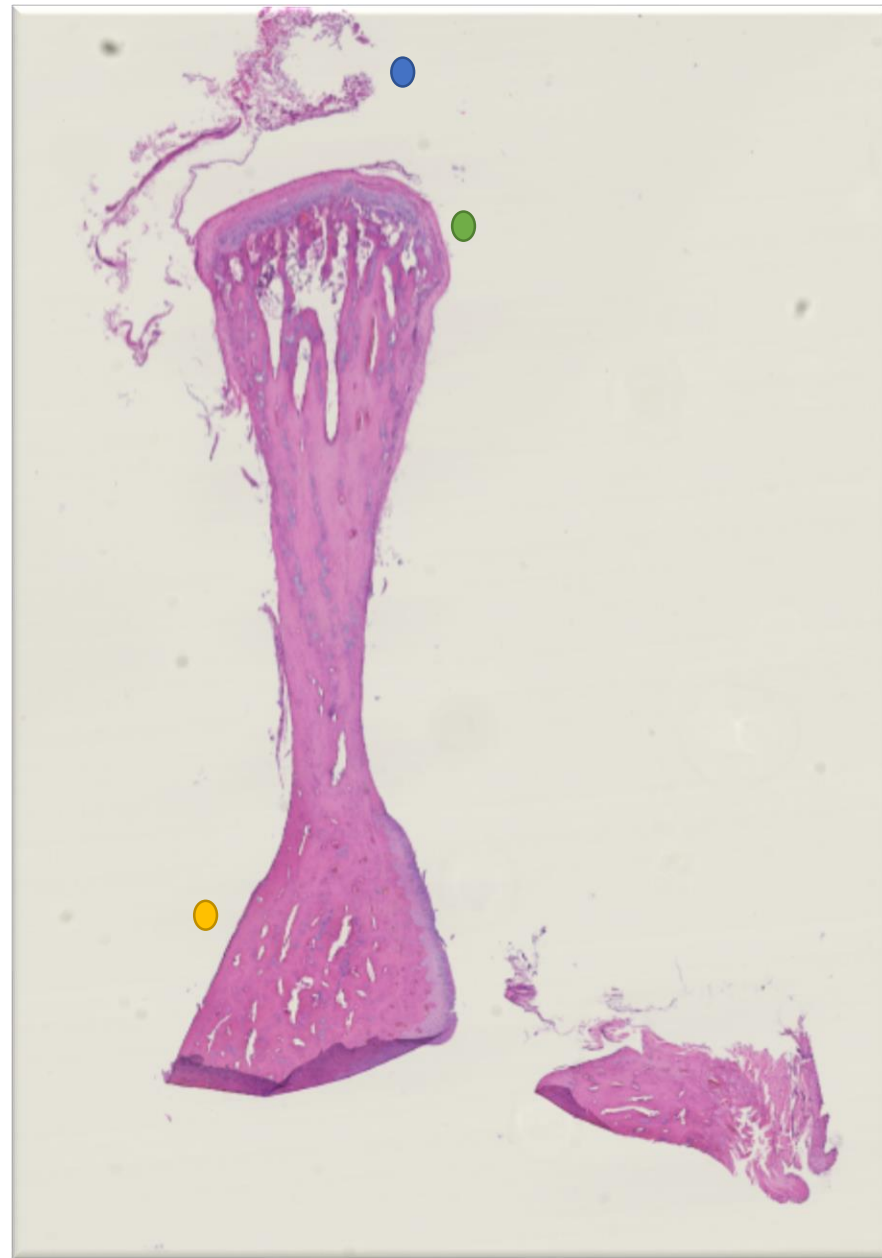

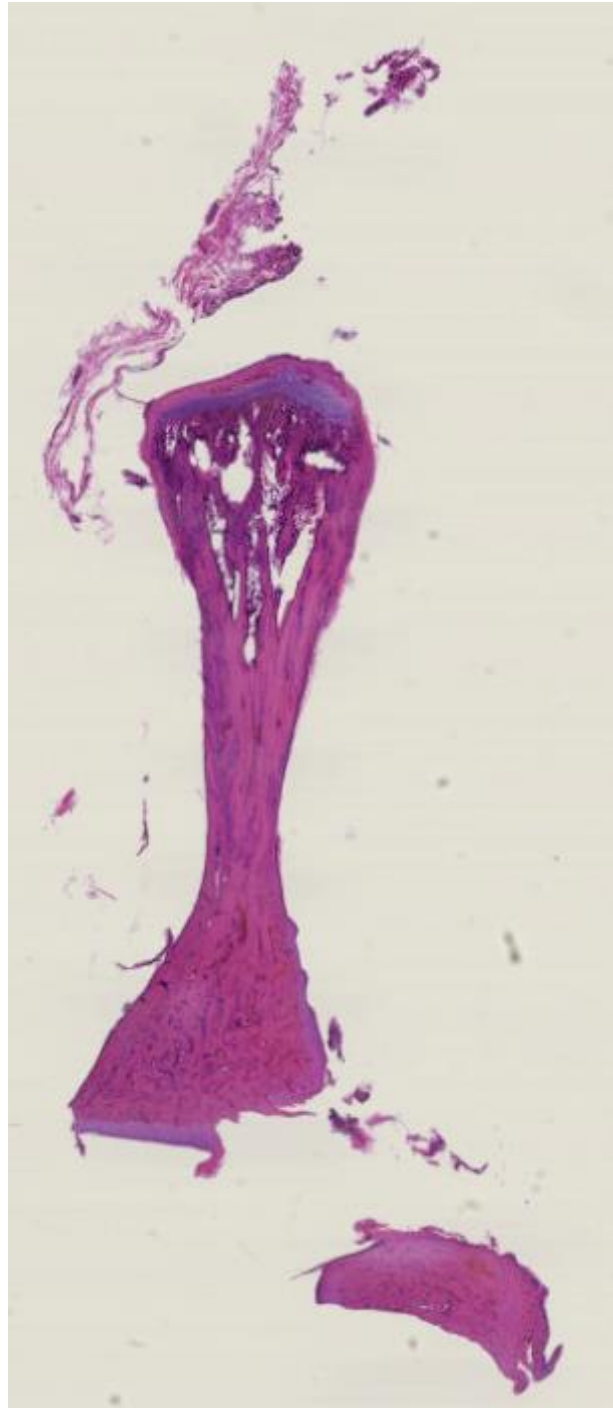

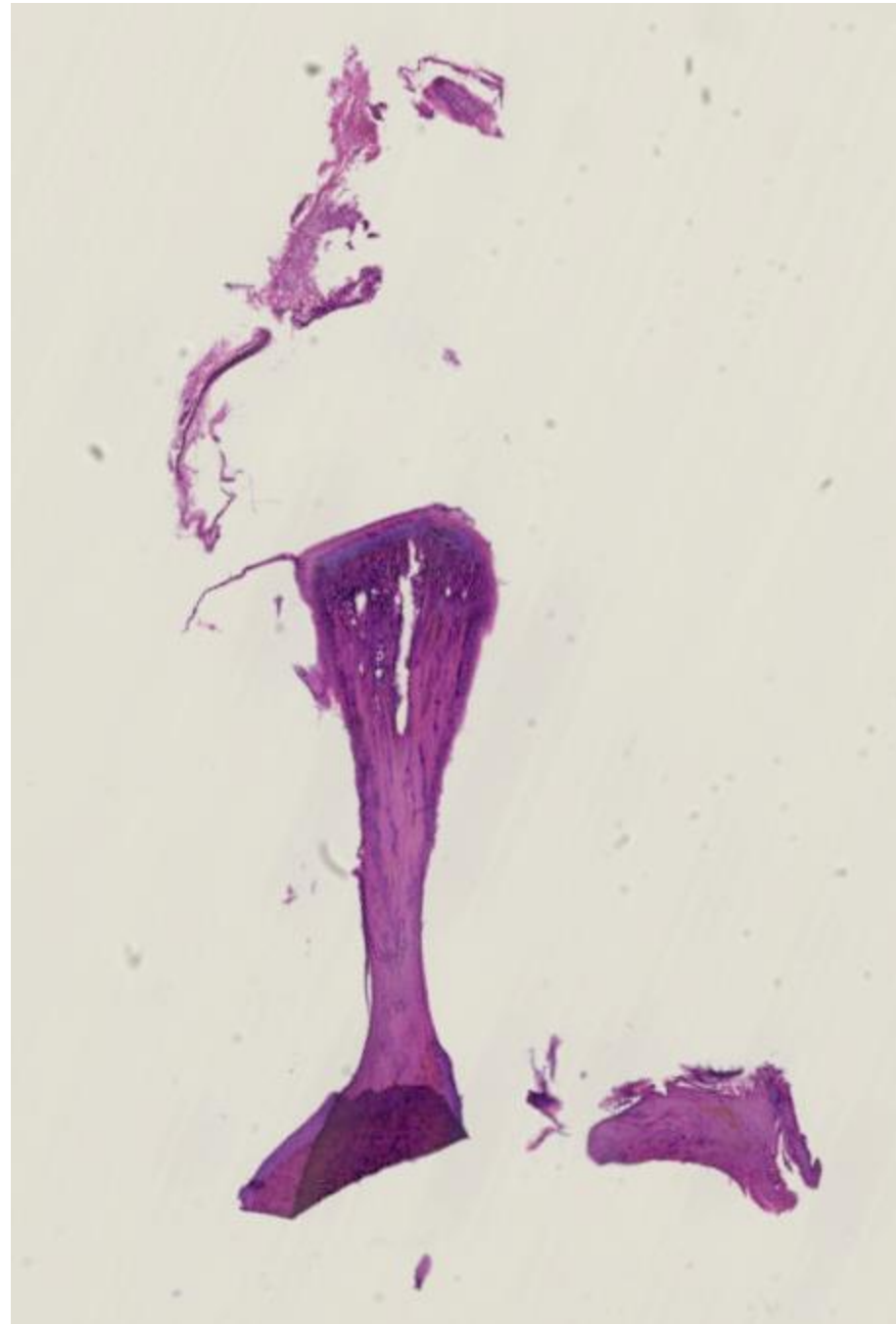

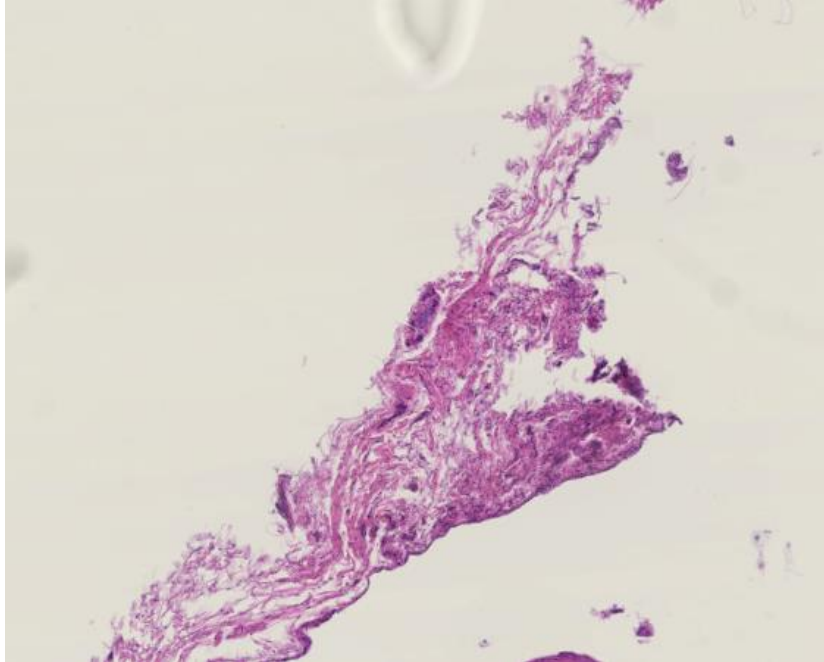

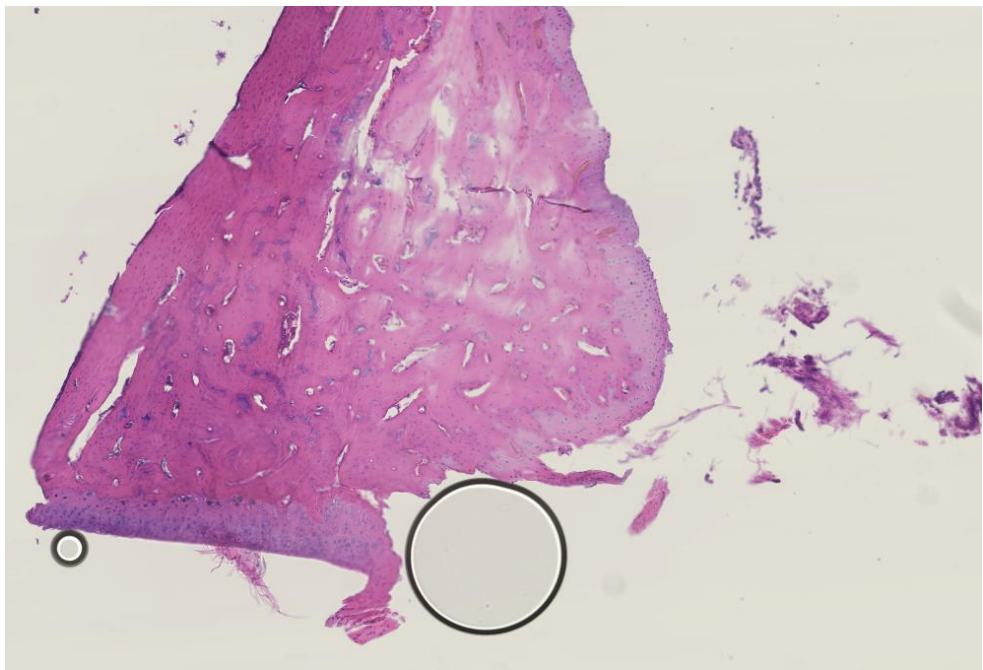

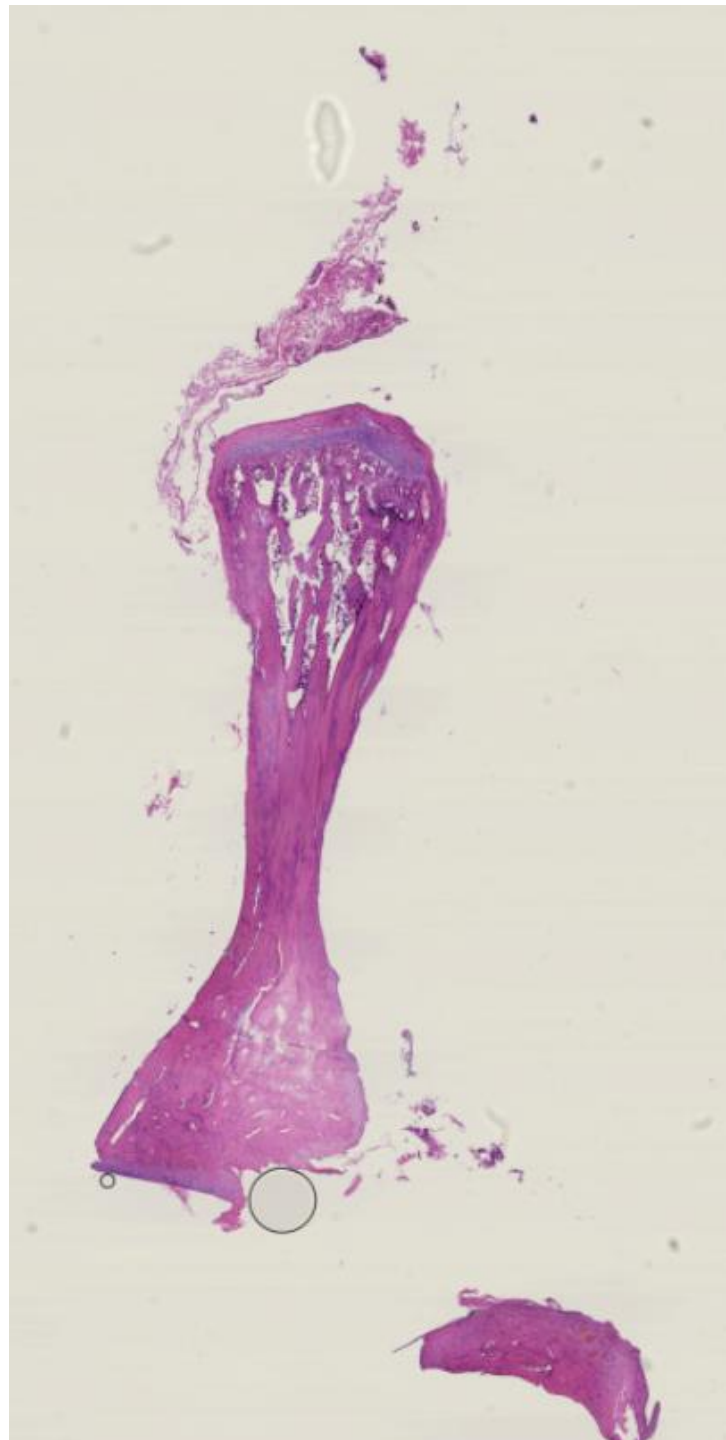

Zoom on the
interface

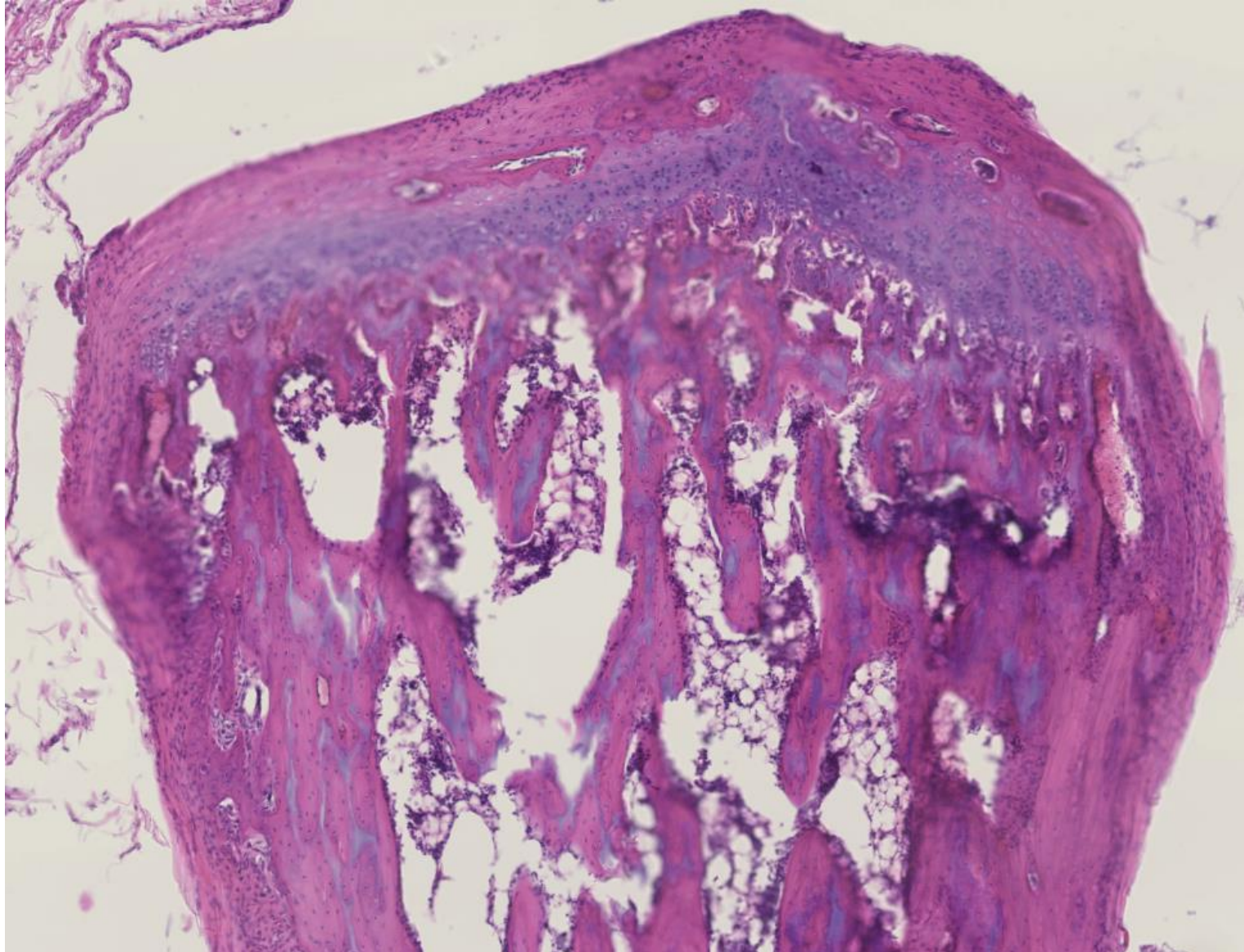

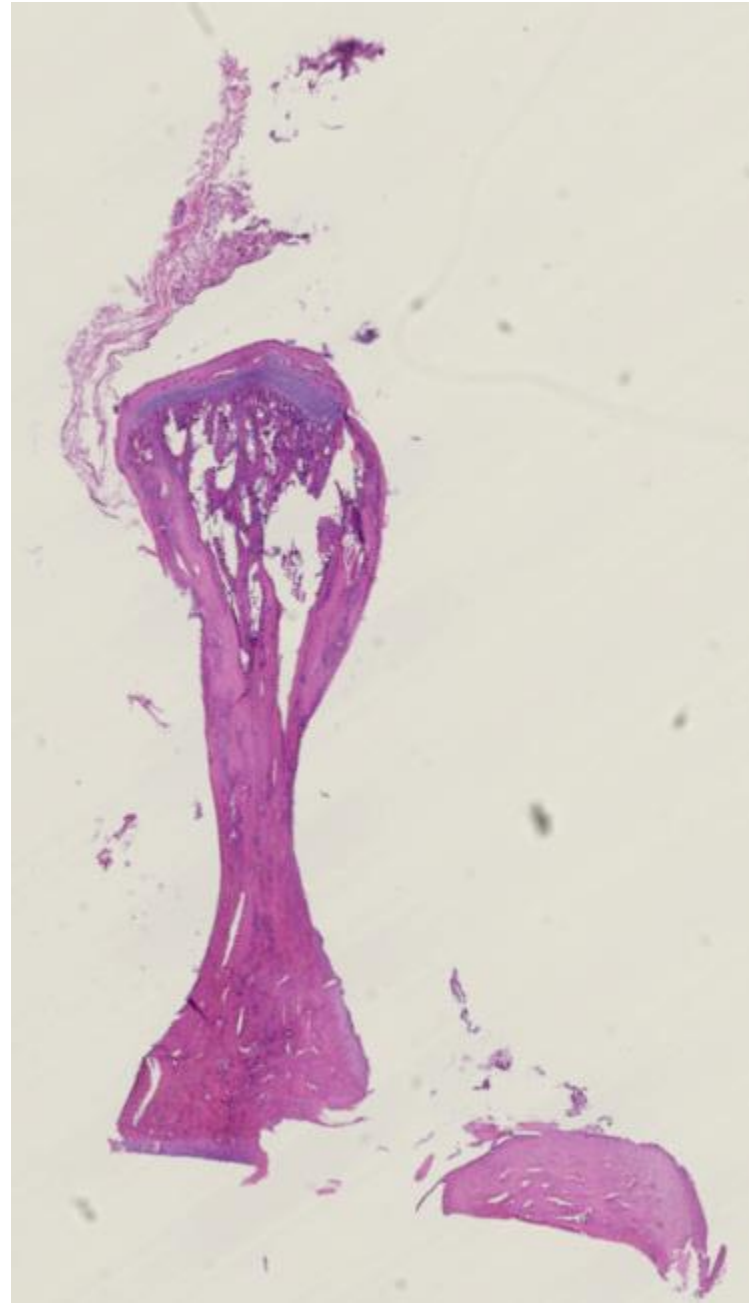

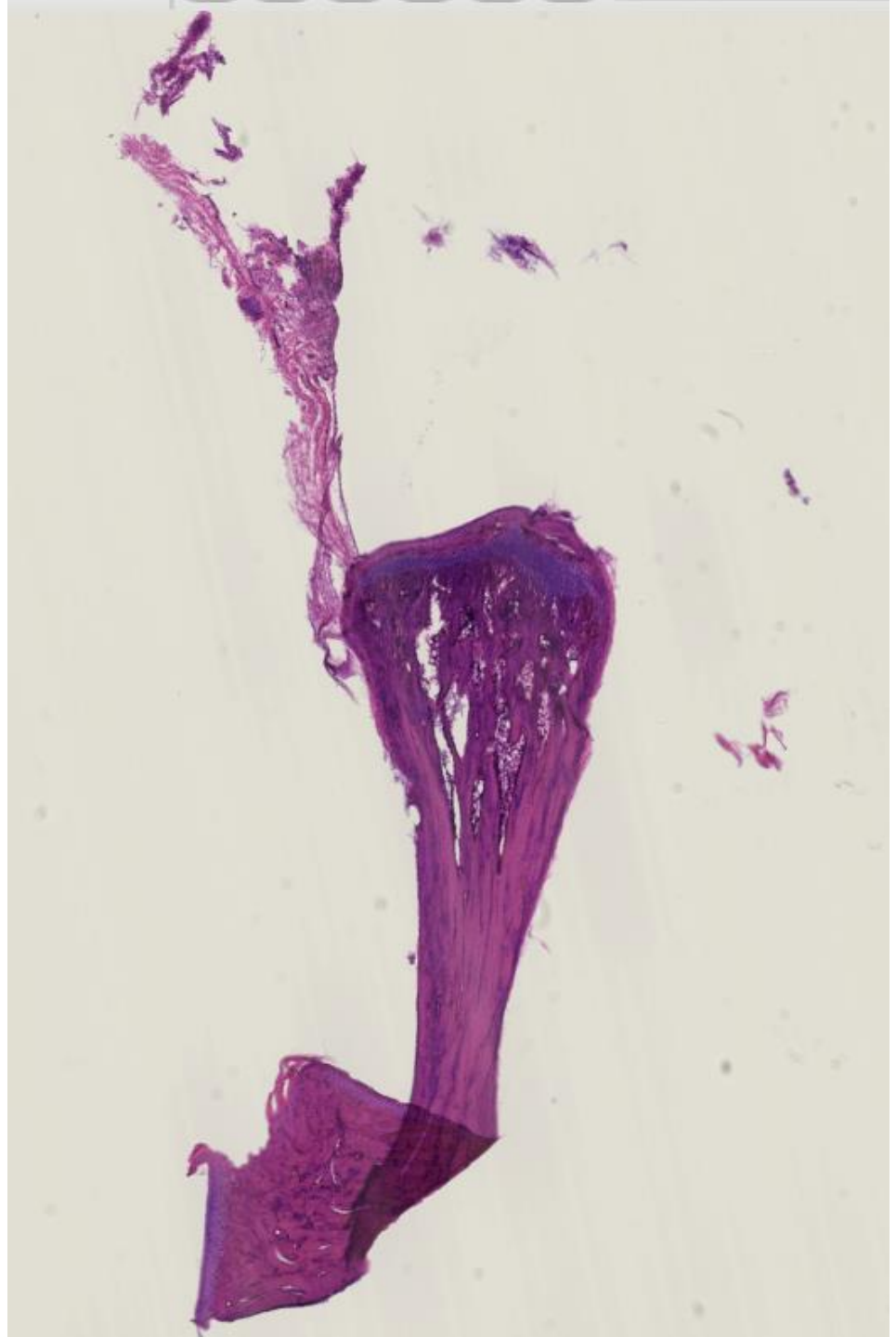

09/02/18 N°2

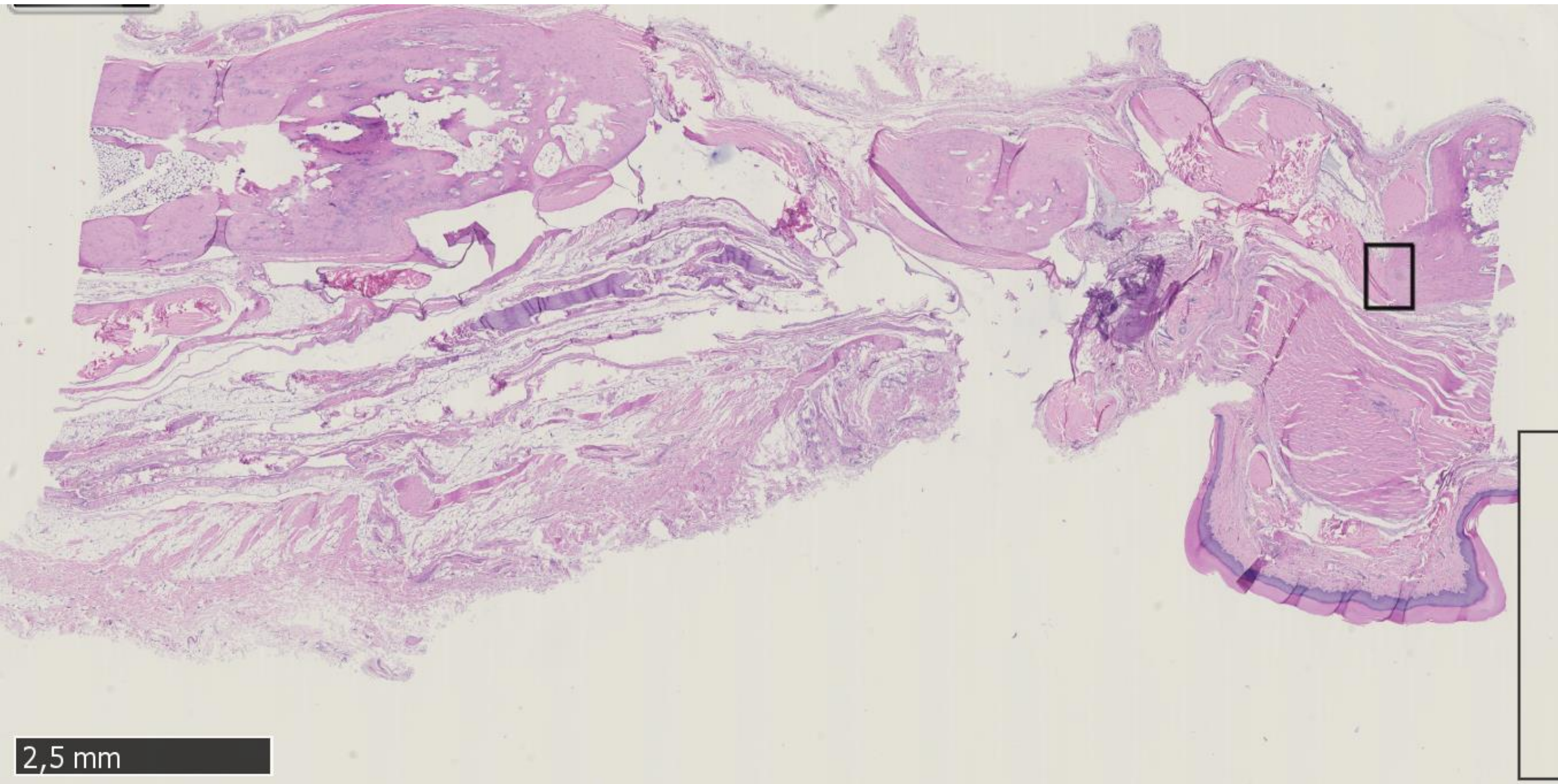

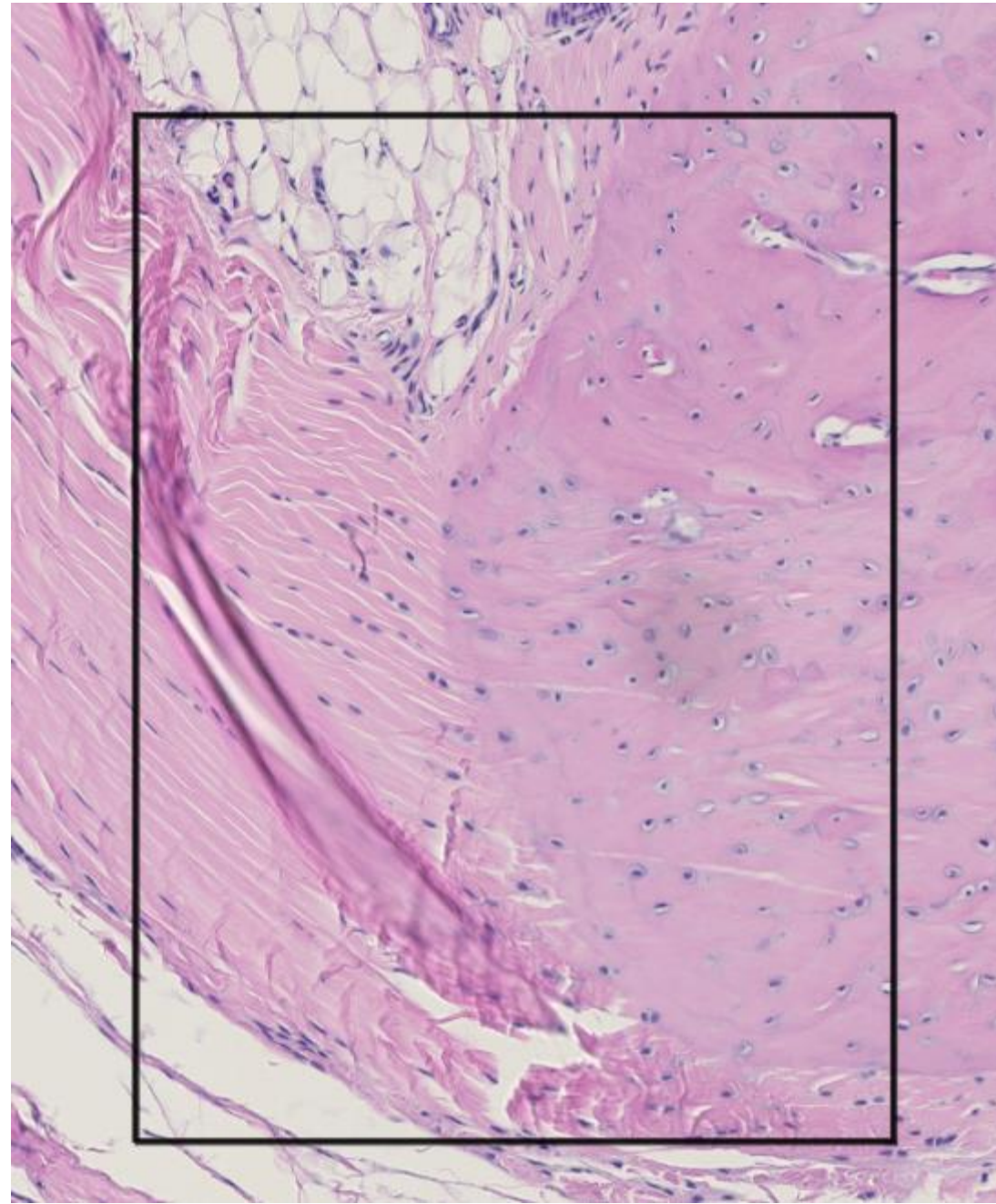

N°4



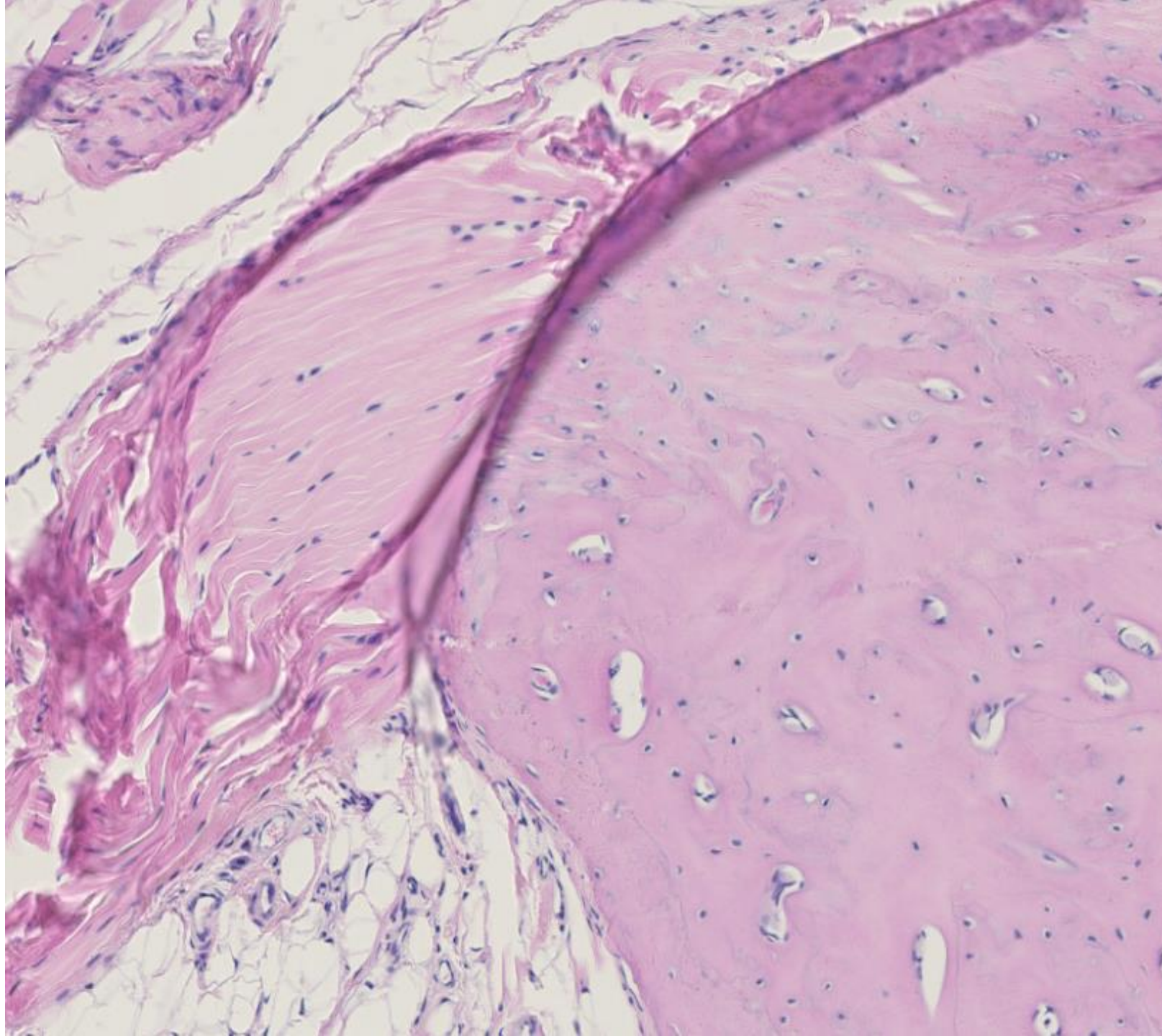

N°5



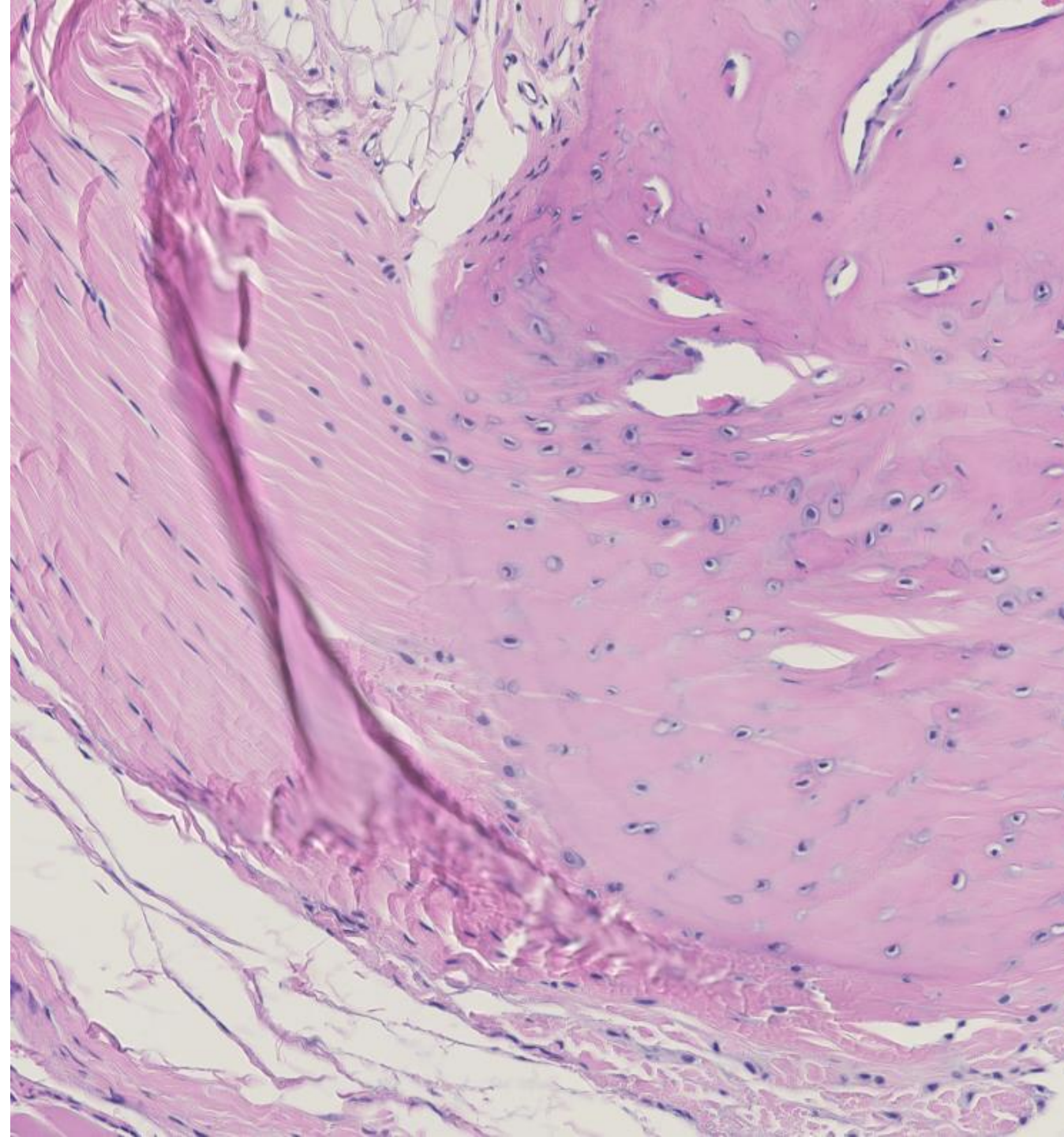

N°5



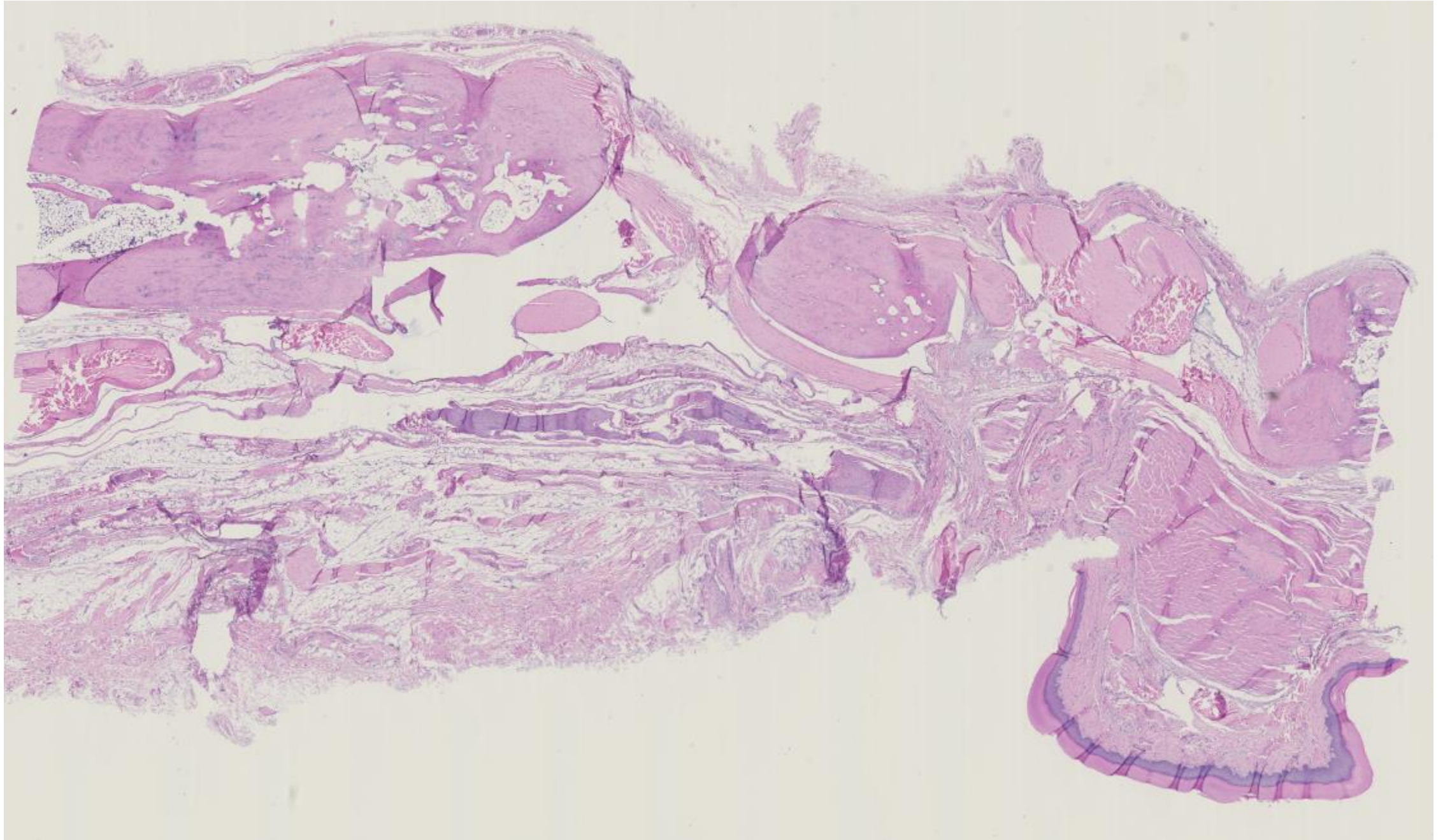

N°6



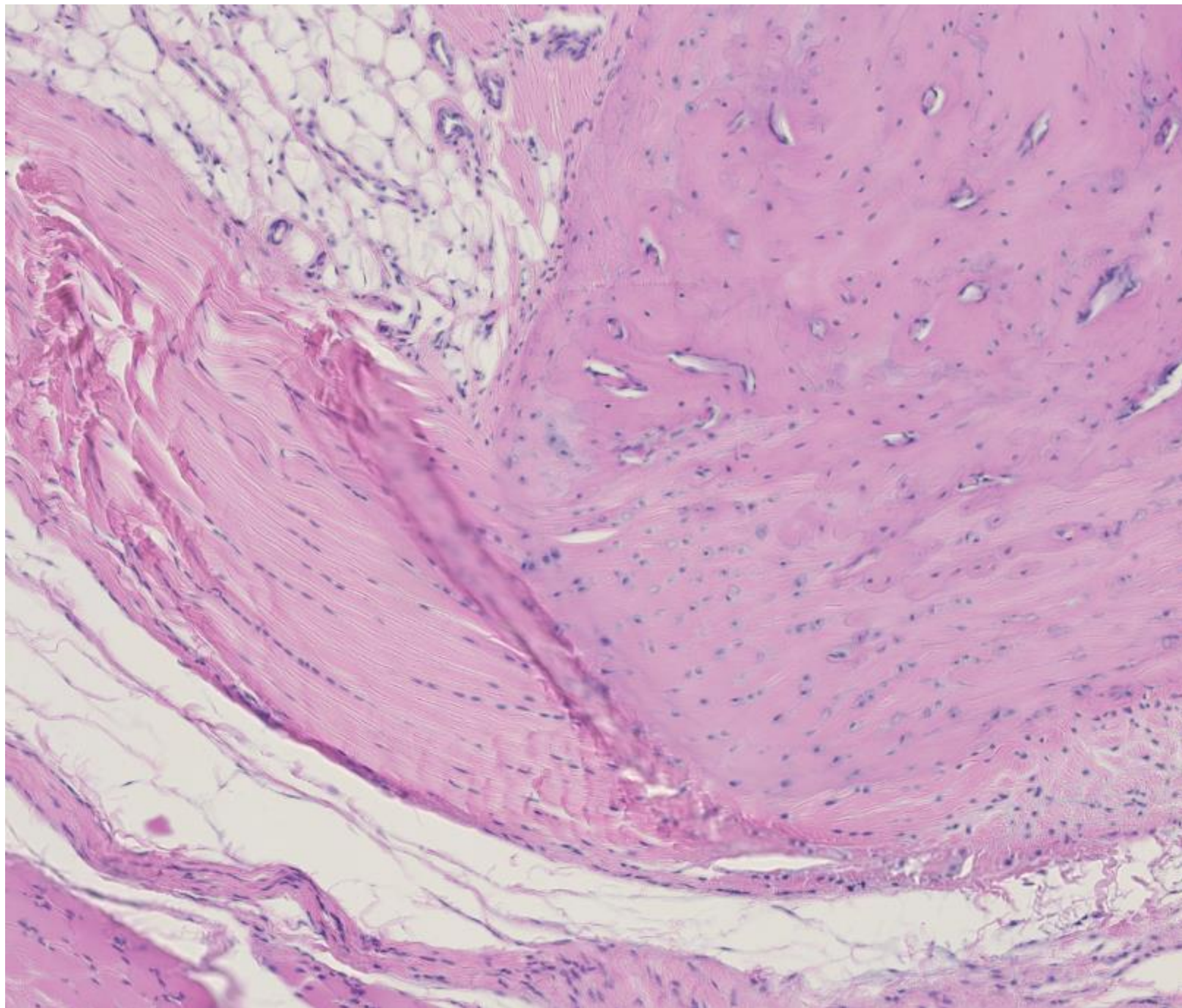

N°7



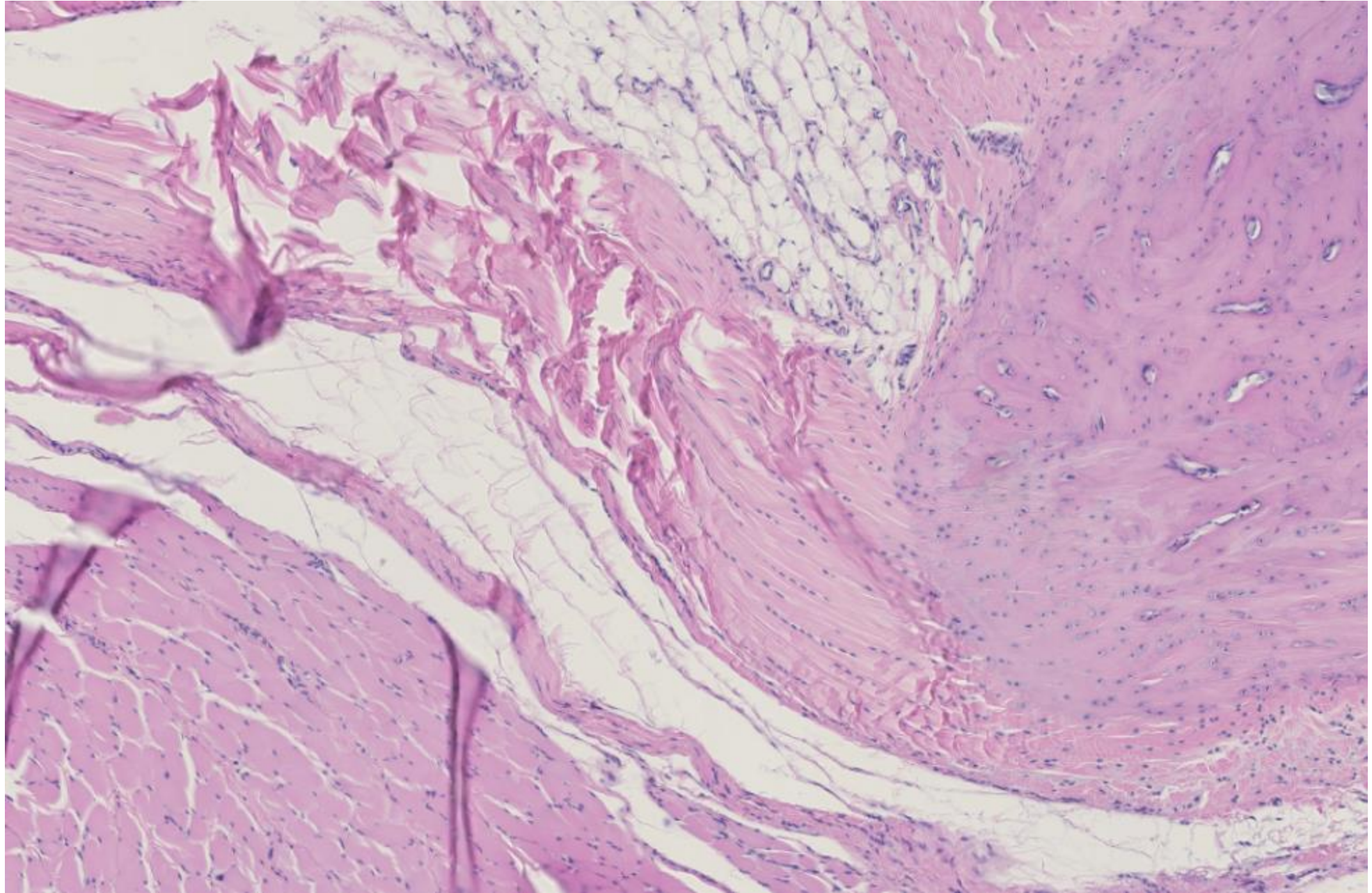

N°9



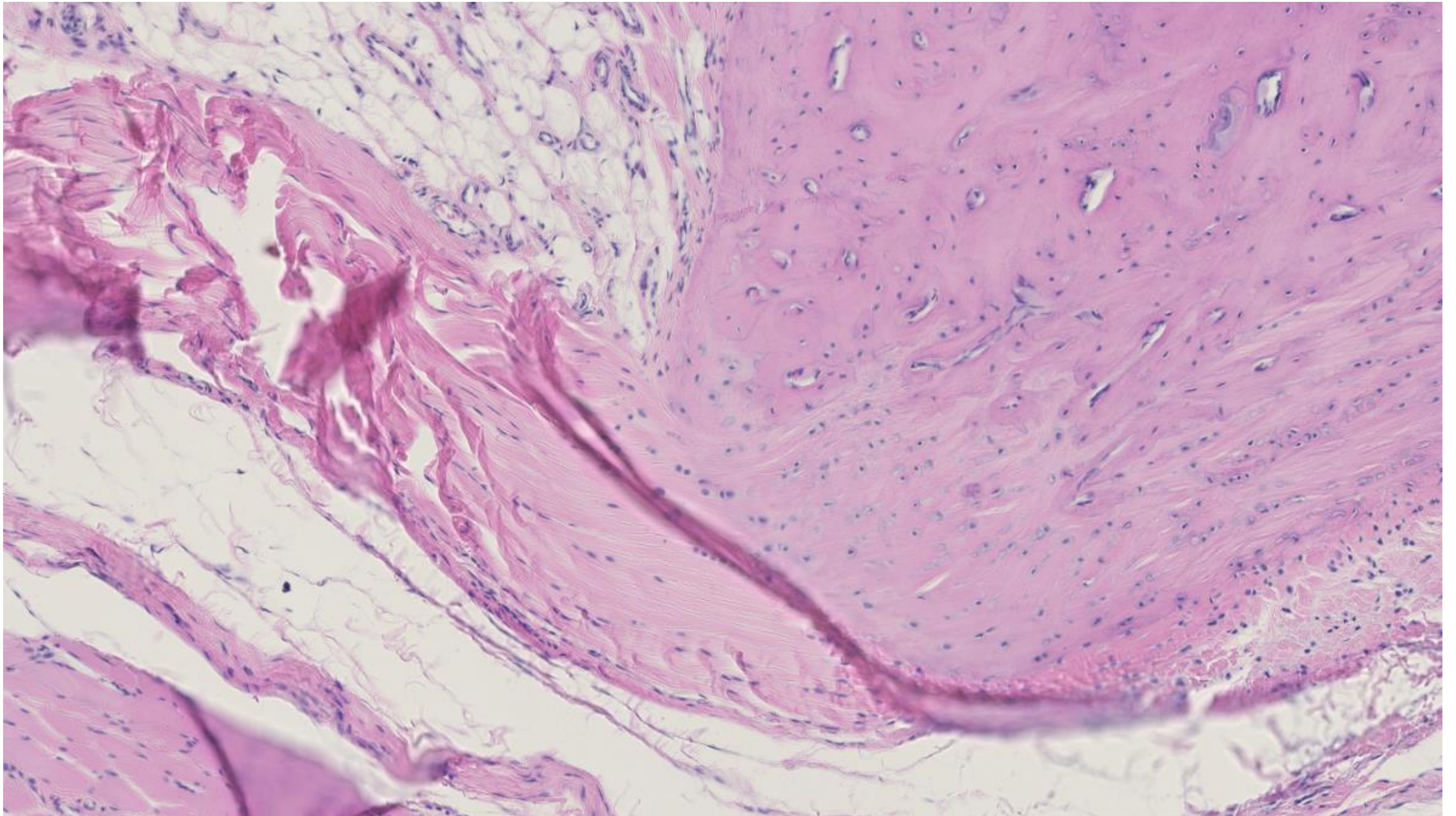

N°10



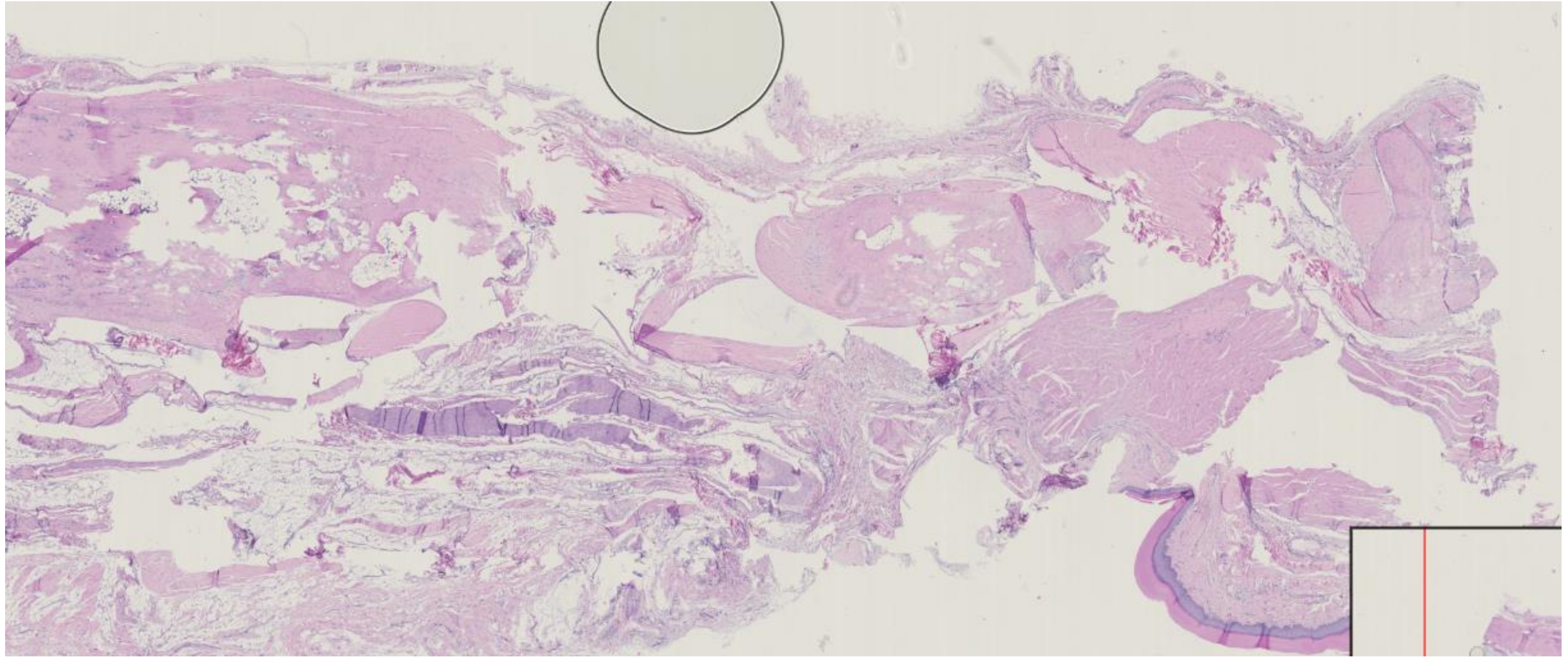

N°10



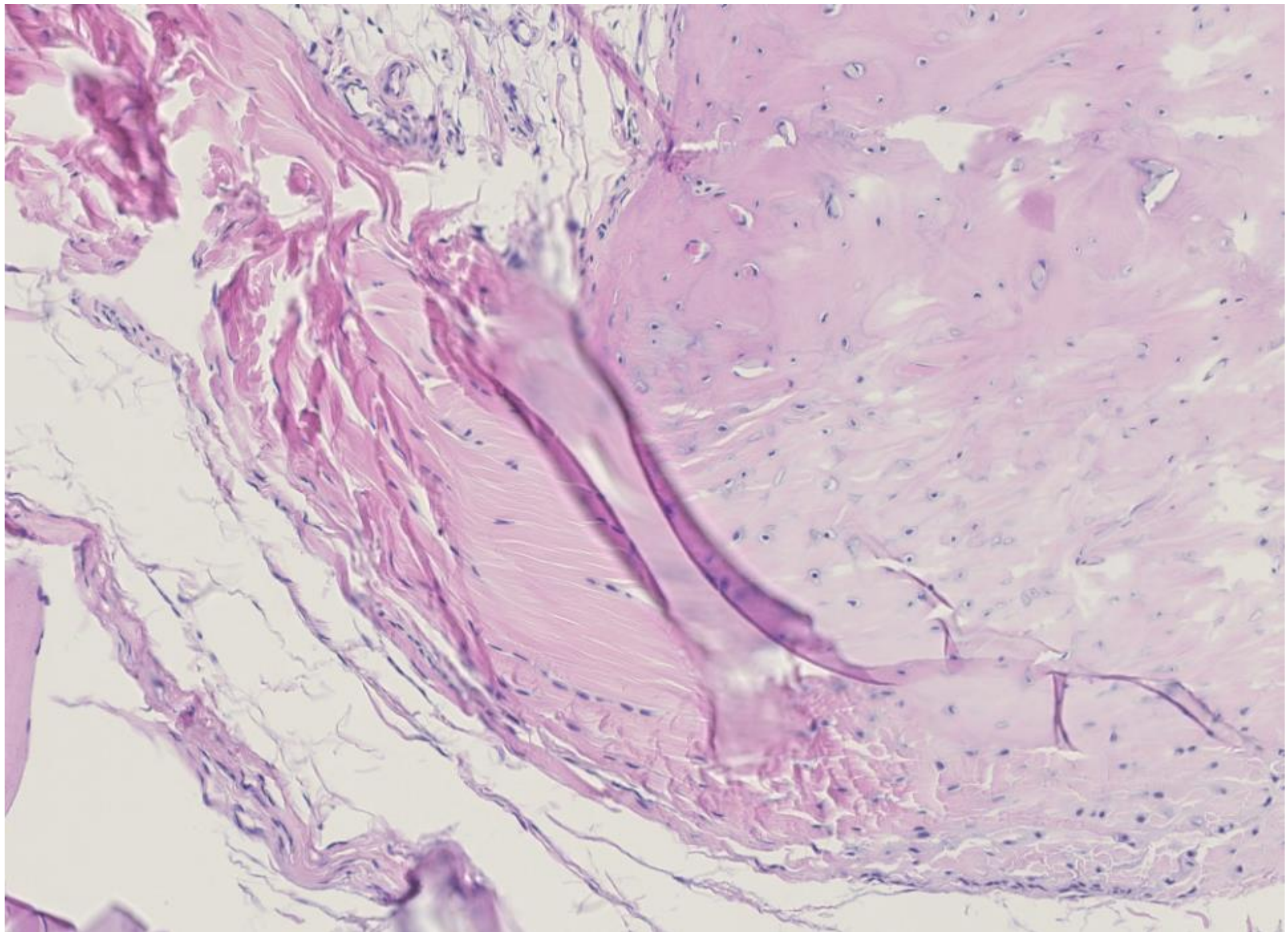

N°11



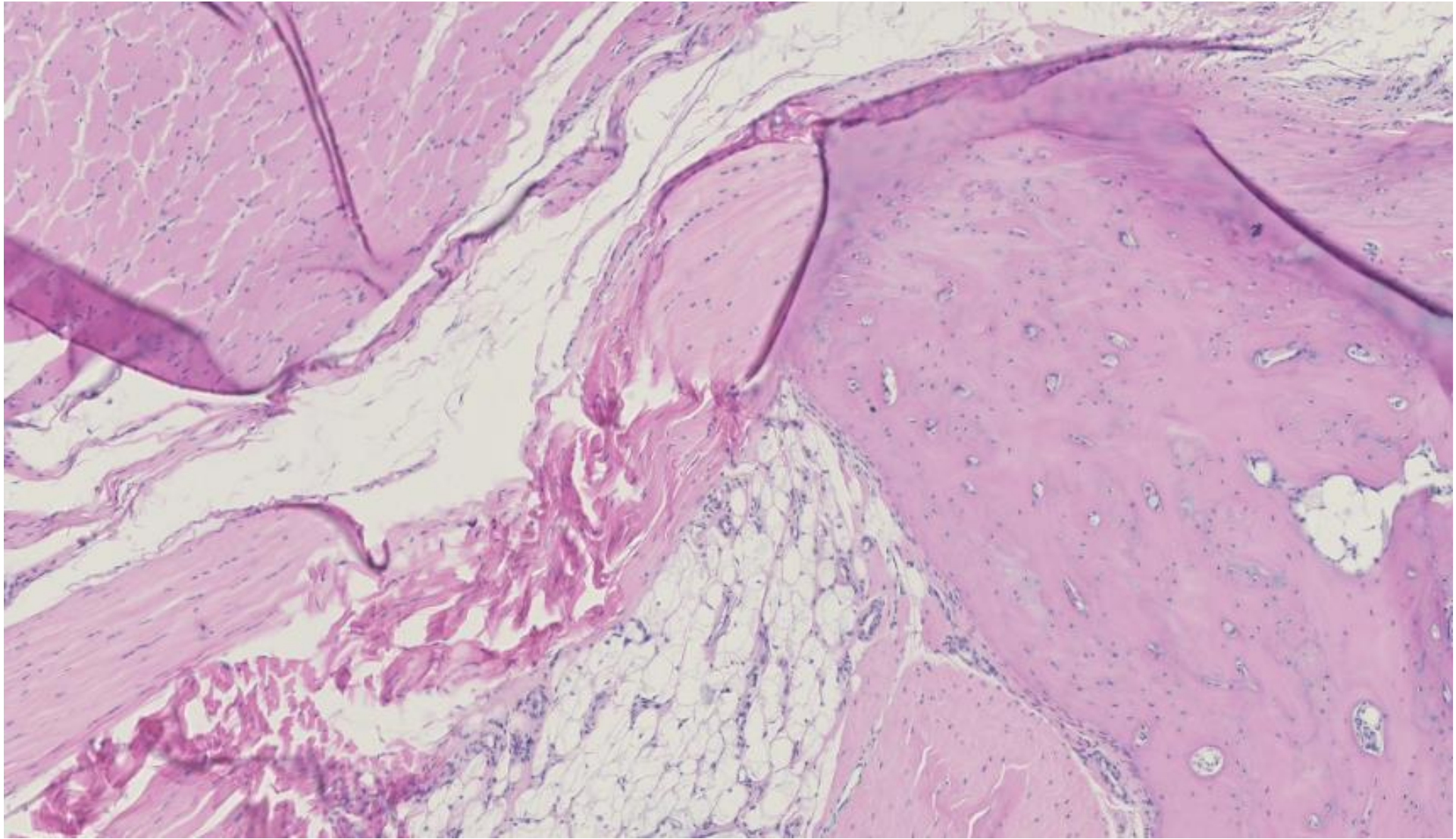

N°12



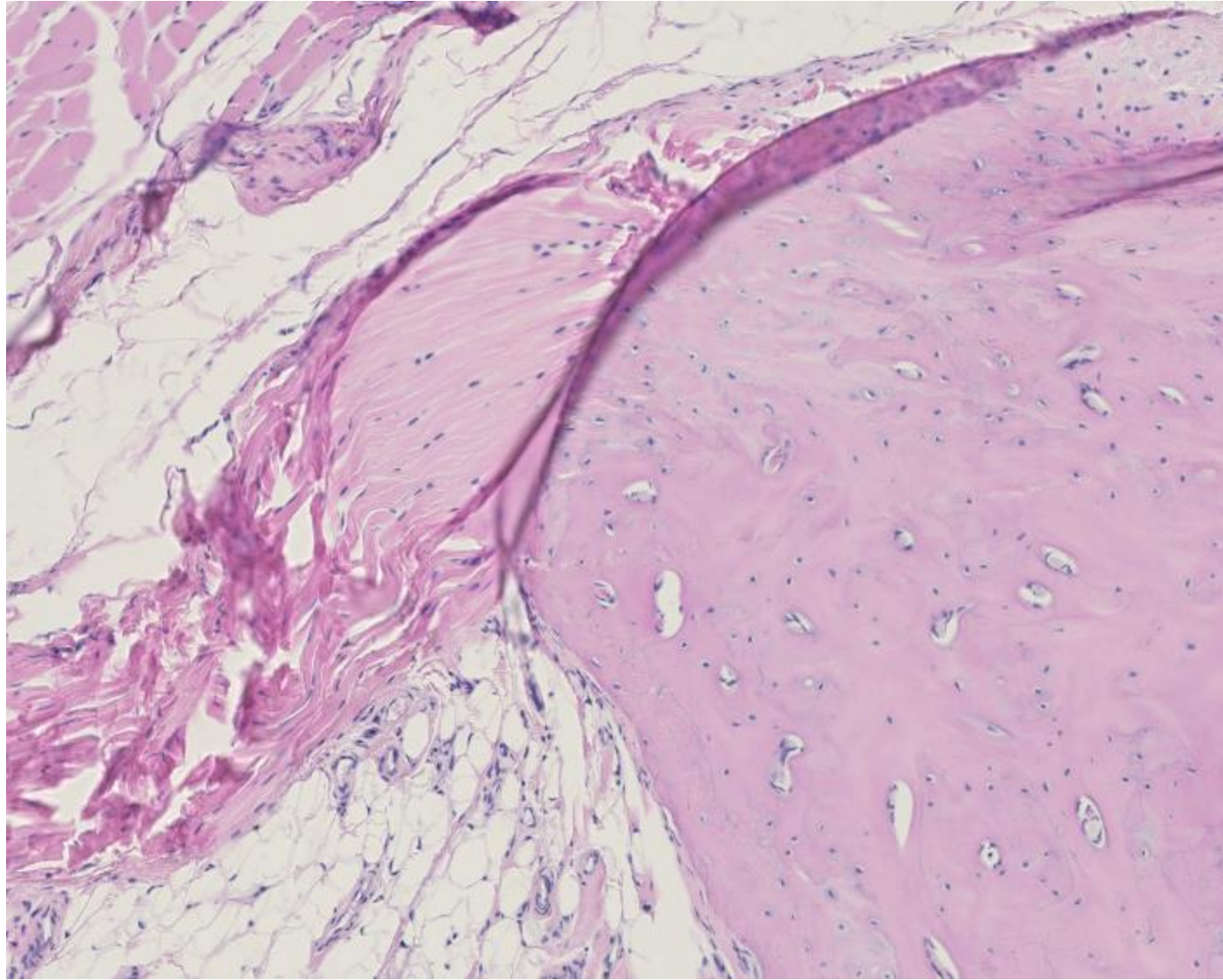

N°18



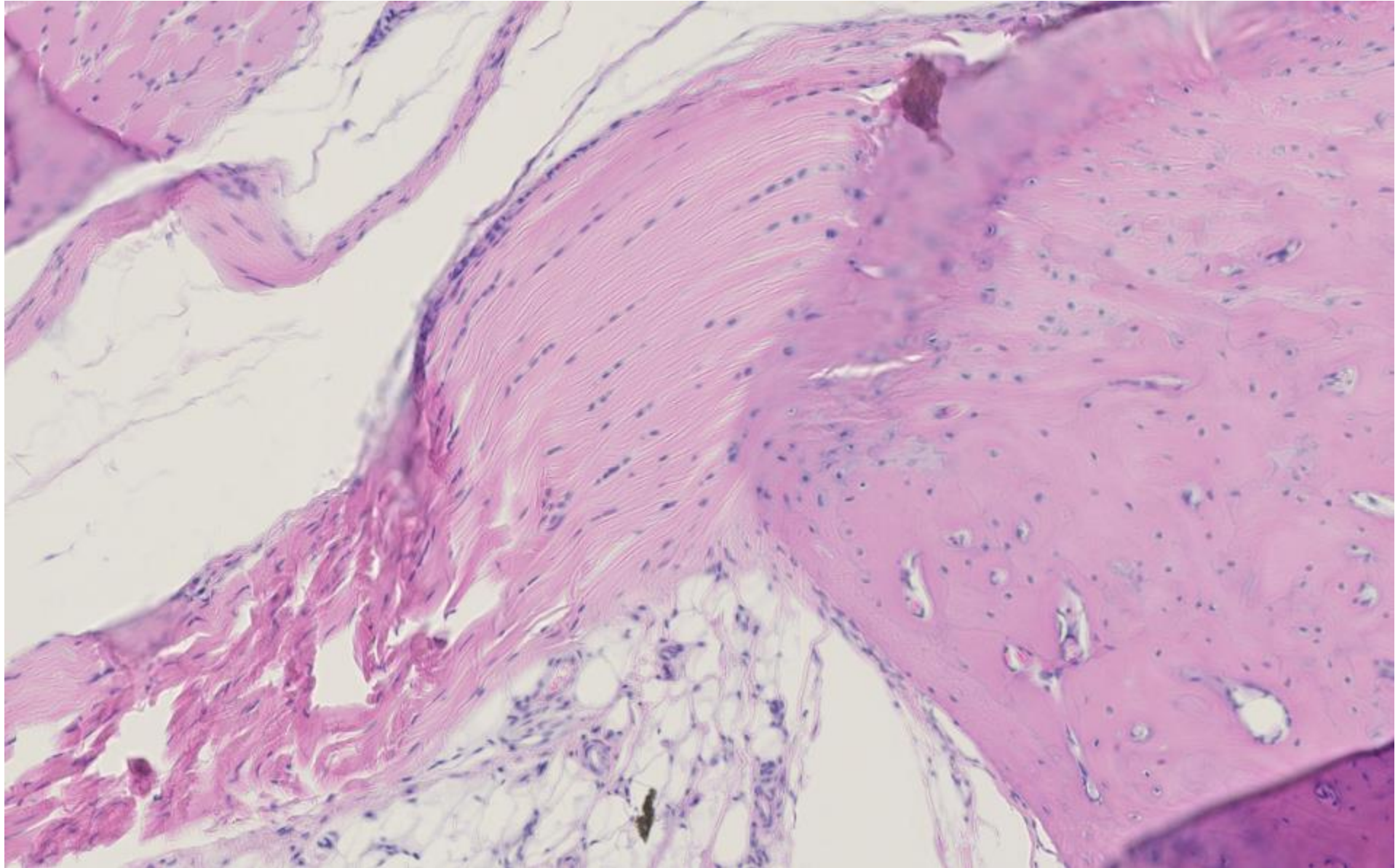

N°20

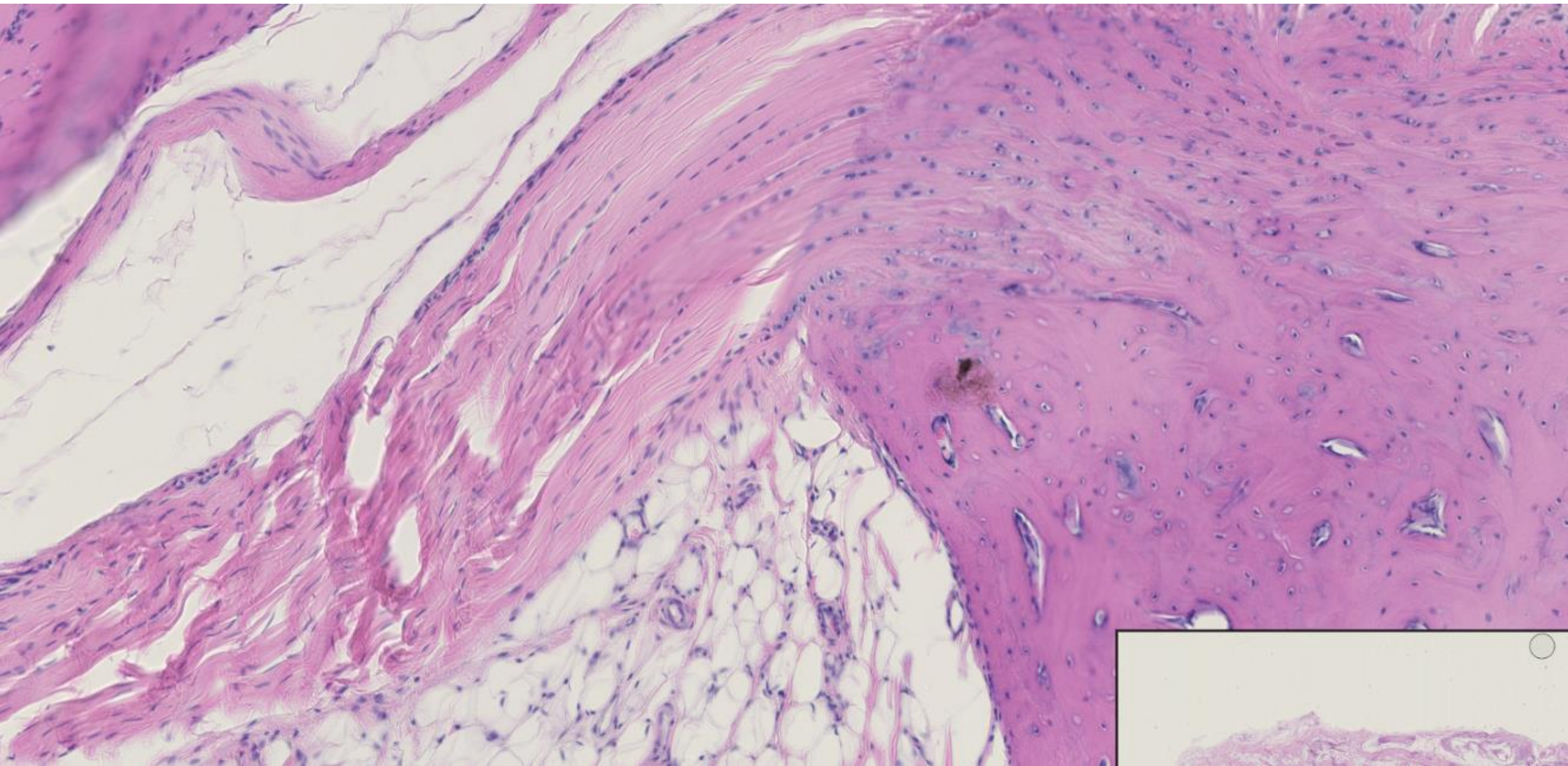

N°25



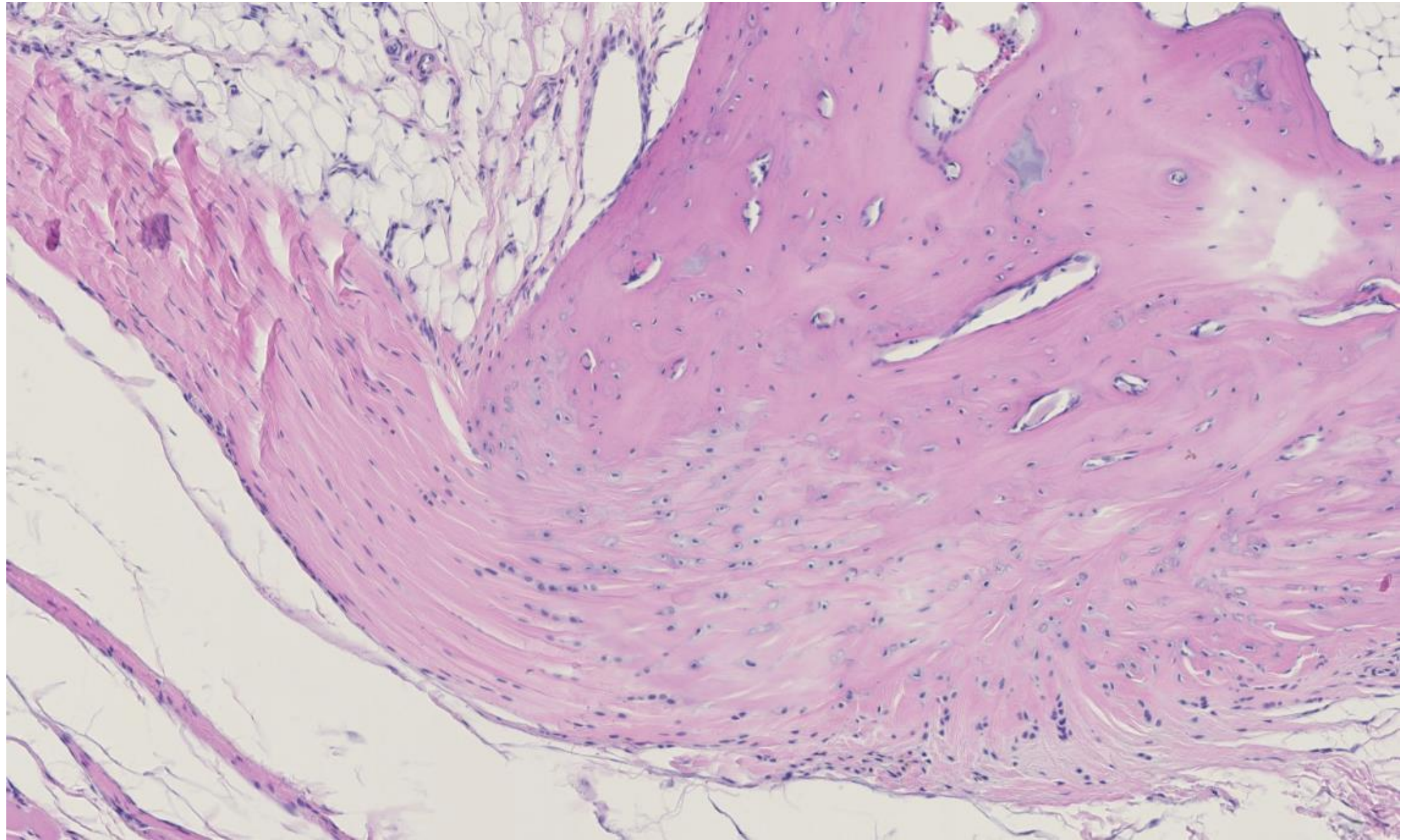

07/02/18

es not
dial +
7/2/18



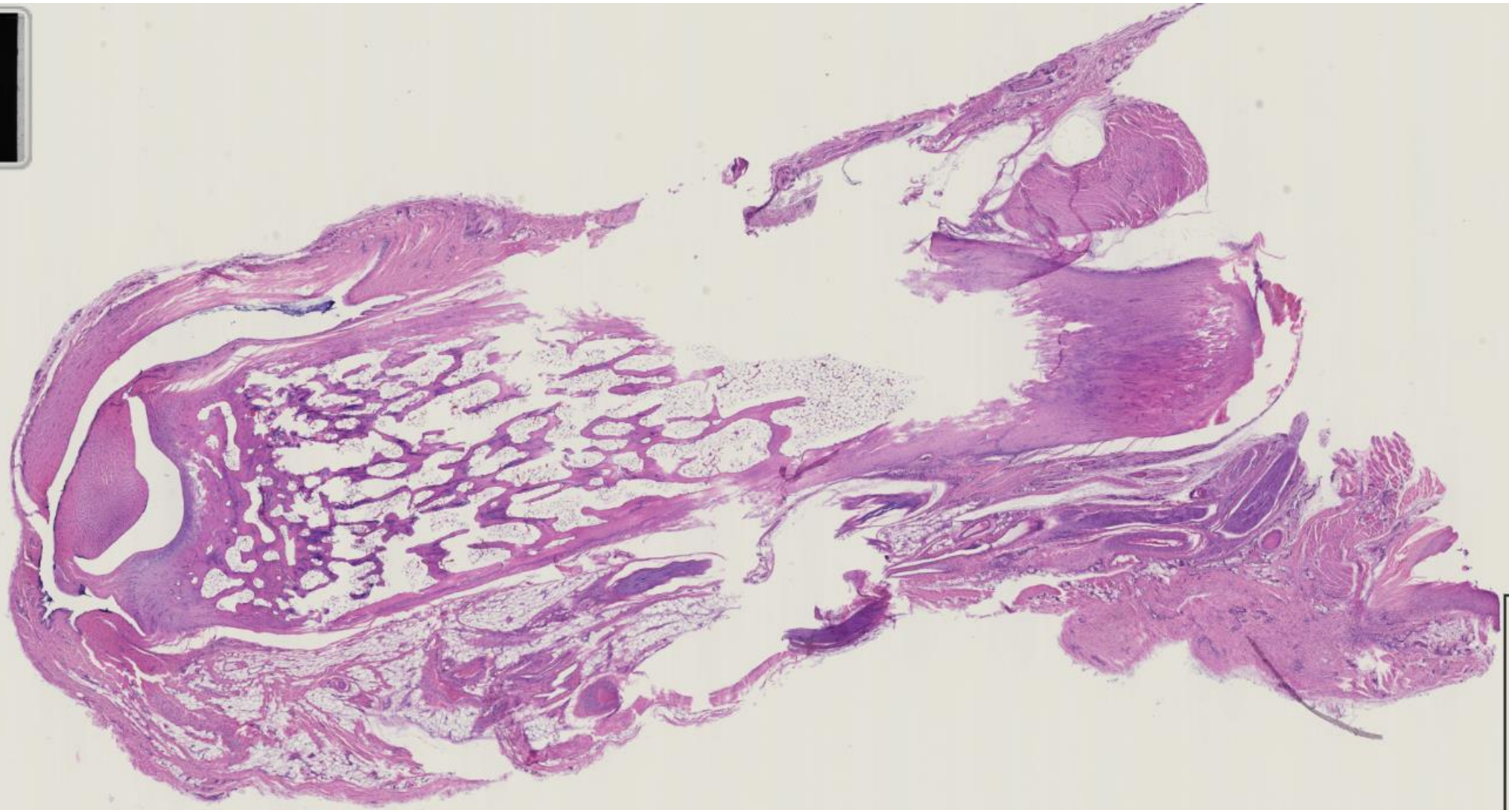

2,5 mm

os rat
décal +
7/12/18

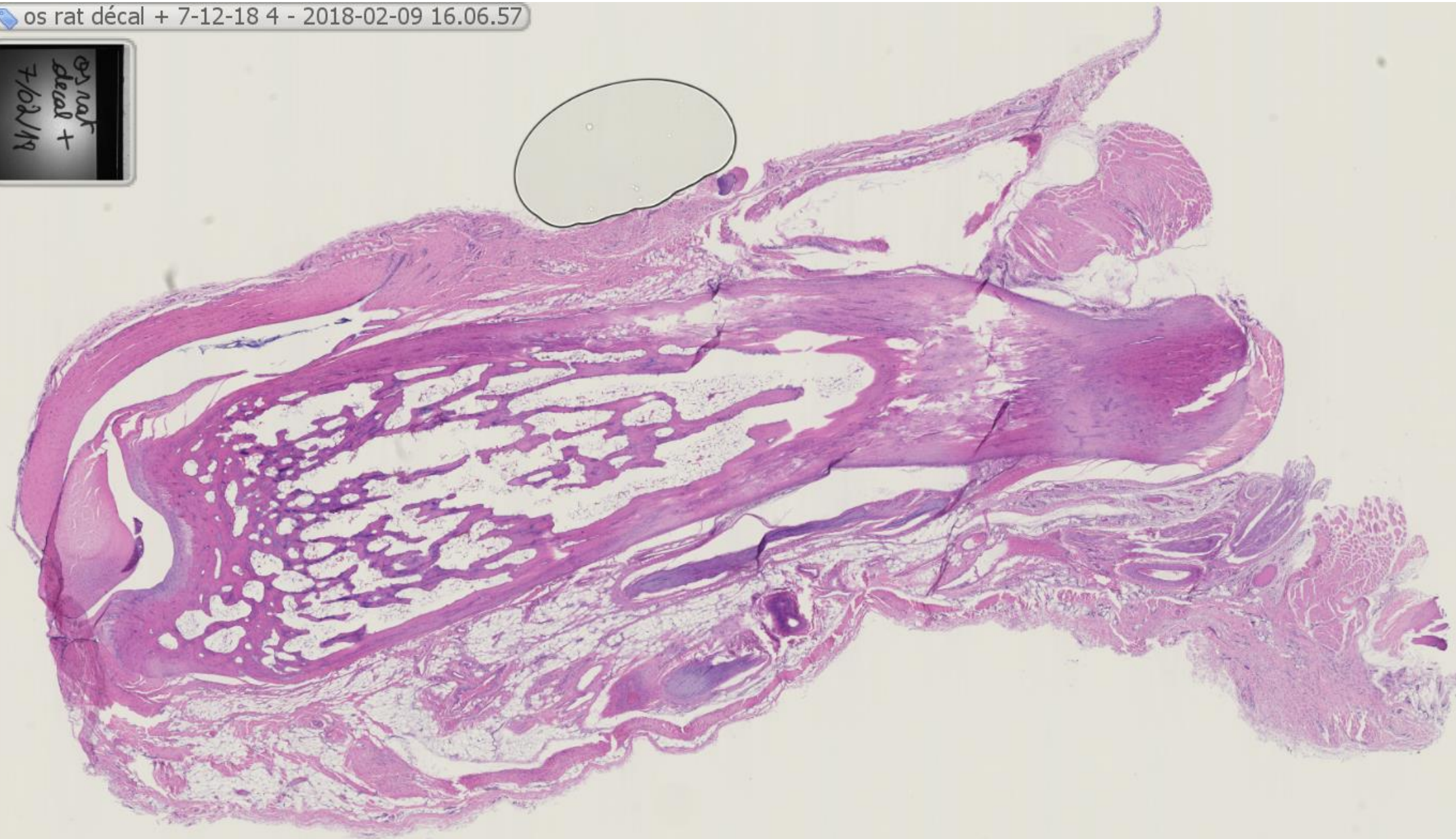

2,5 mm

Zoom on the
Interface ?

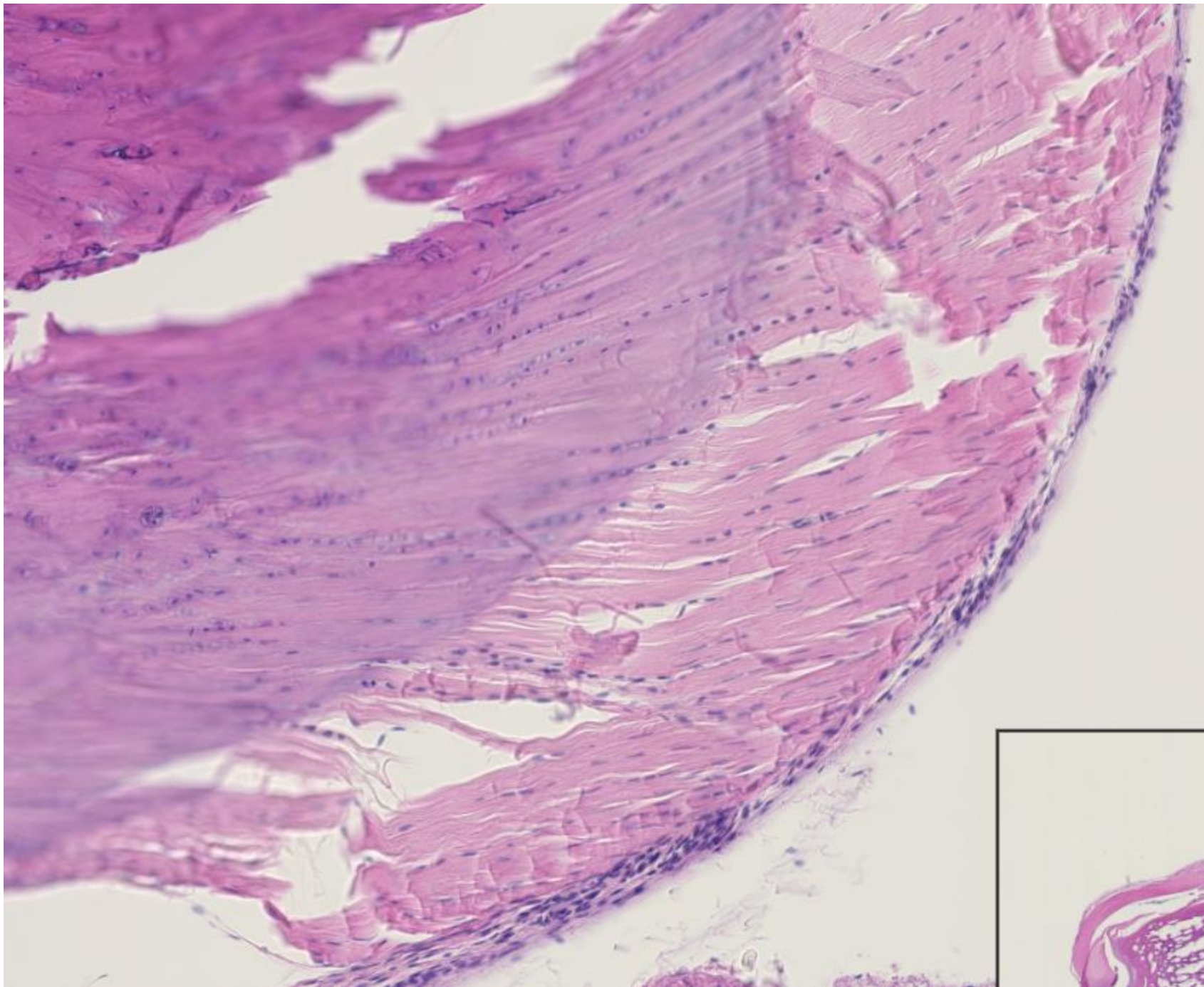

What is this
part?

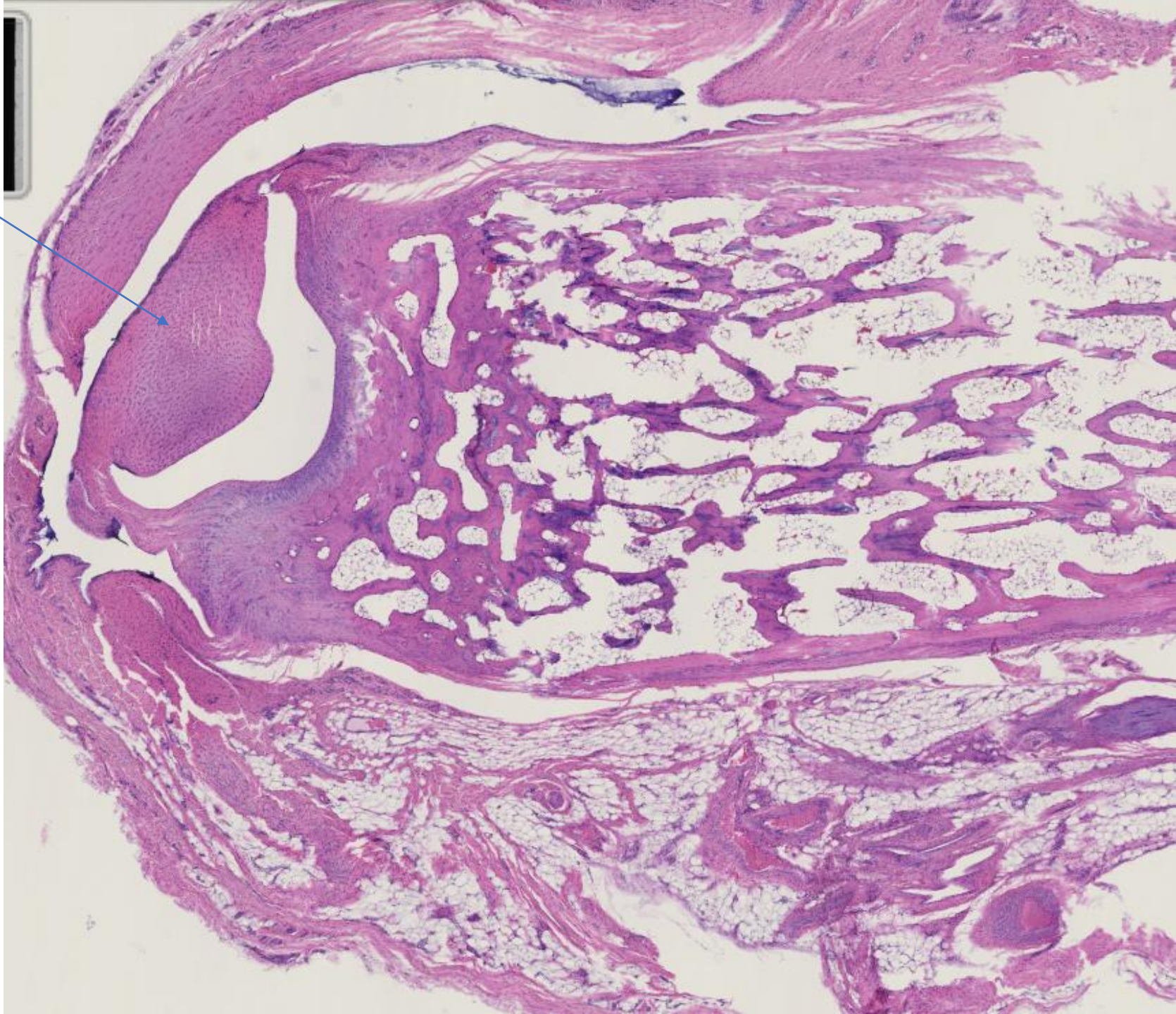

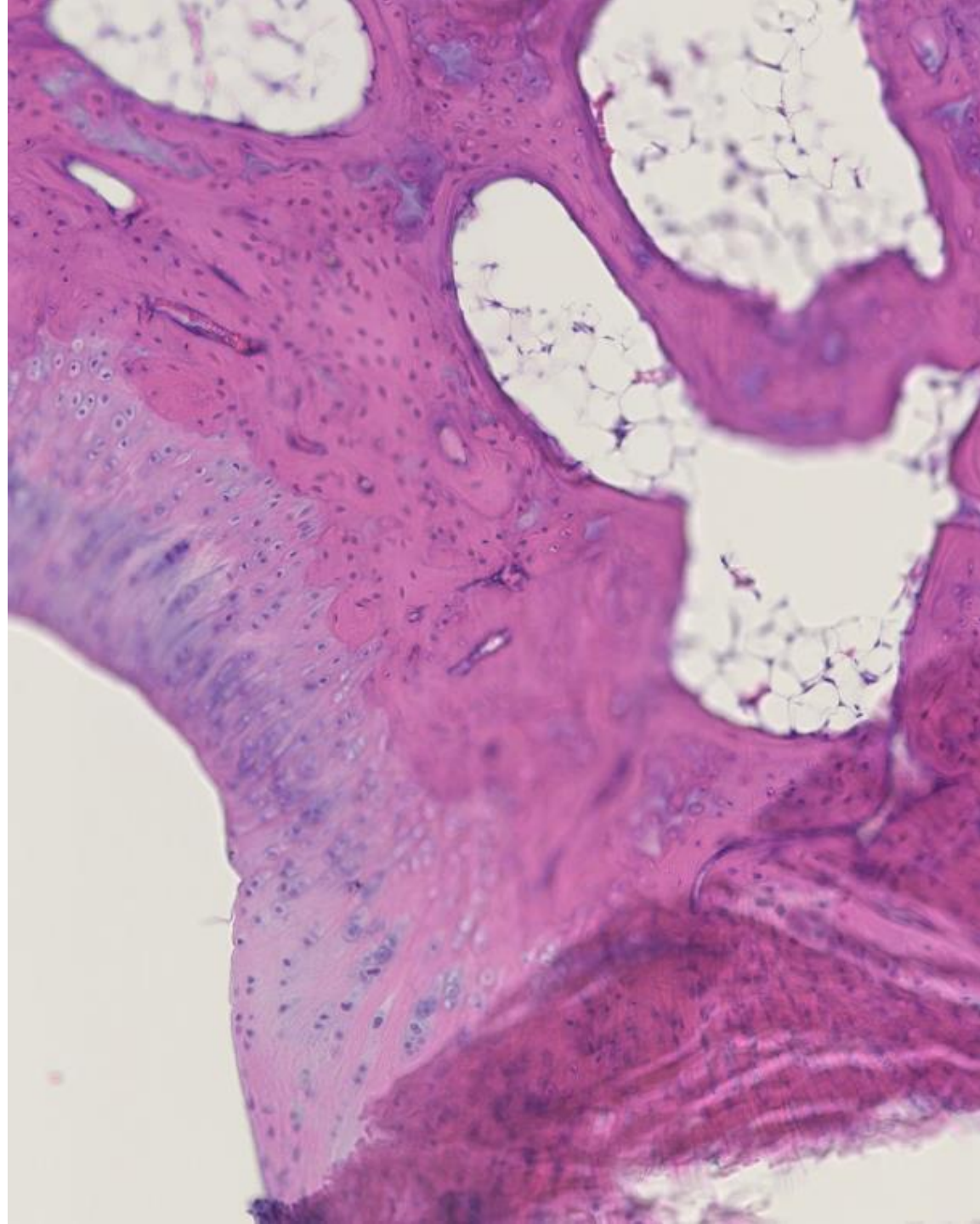

22/02/18 N°1

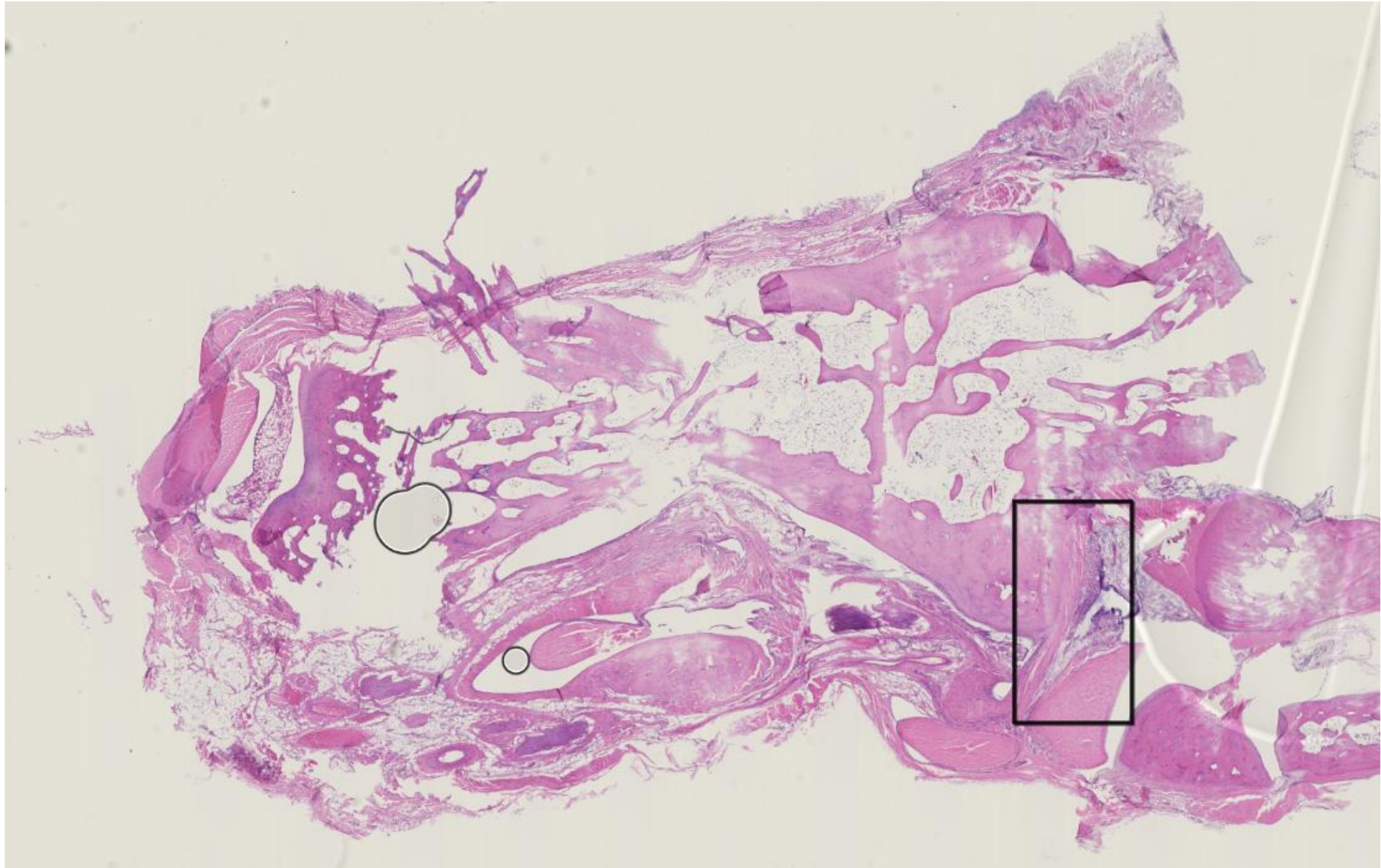

N°1



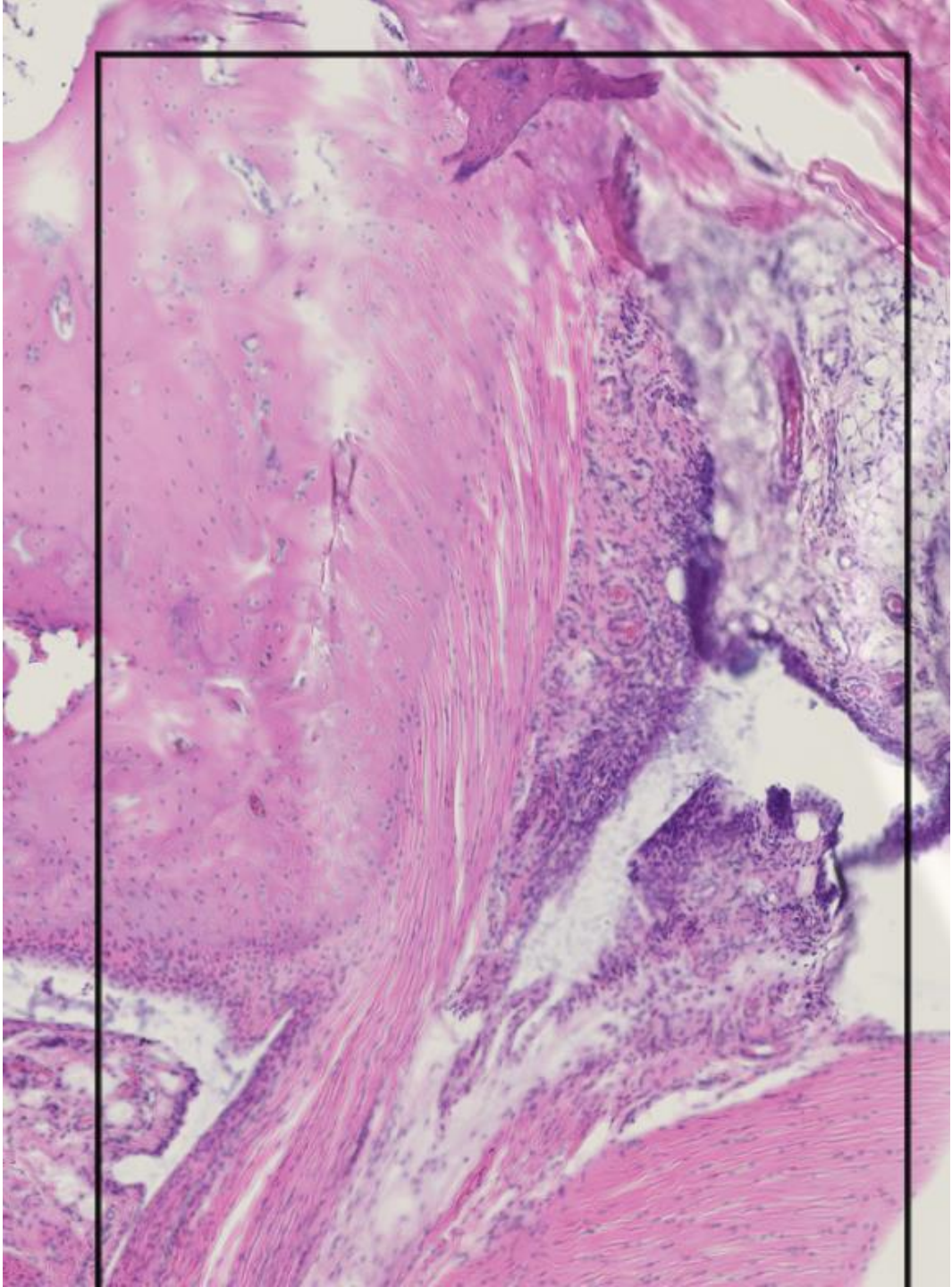

N°1







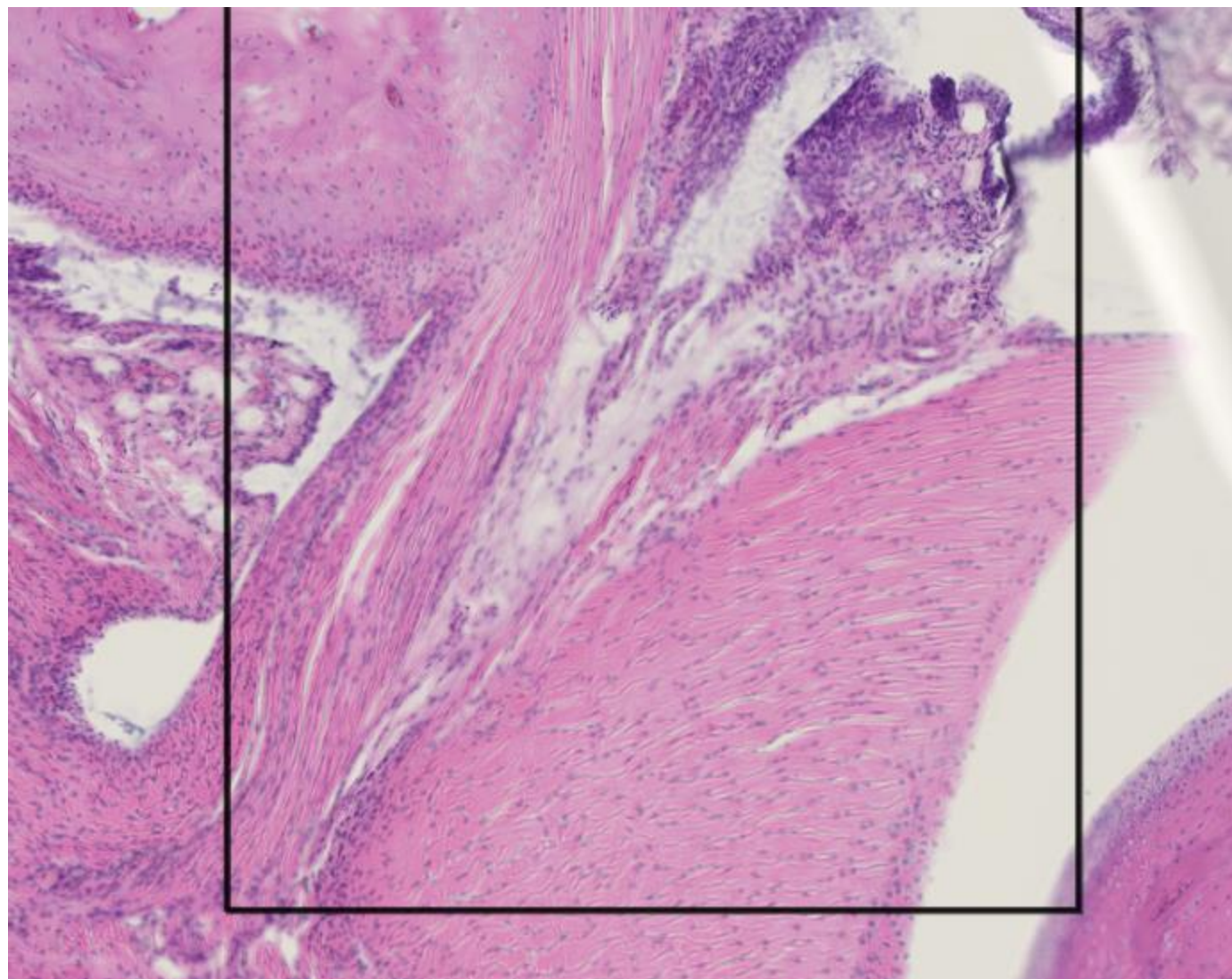

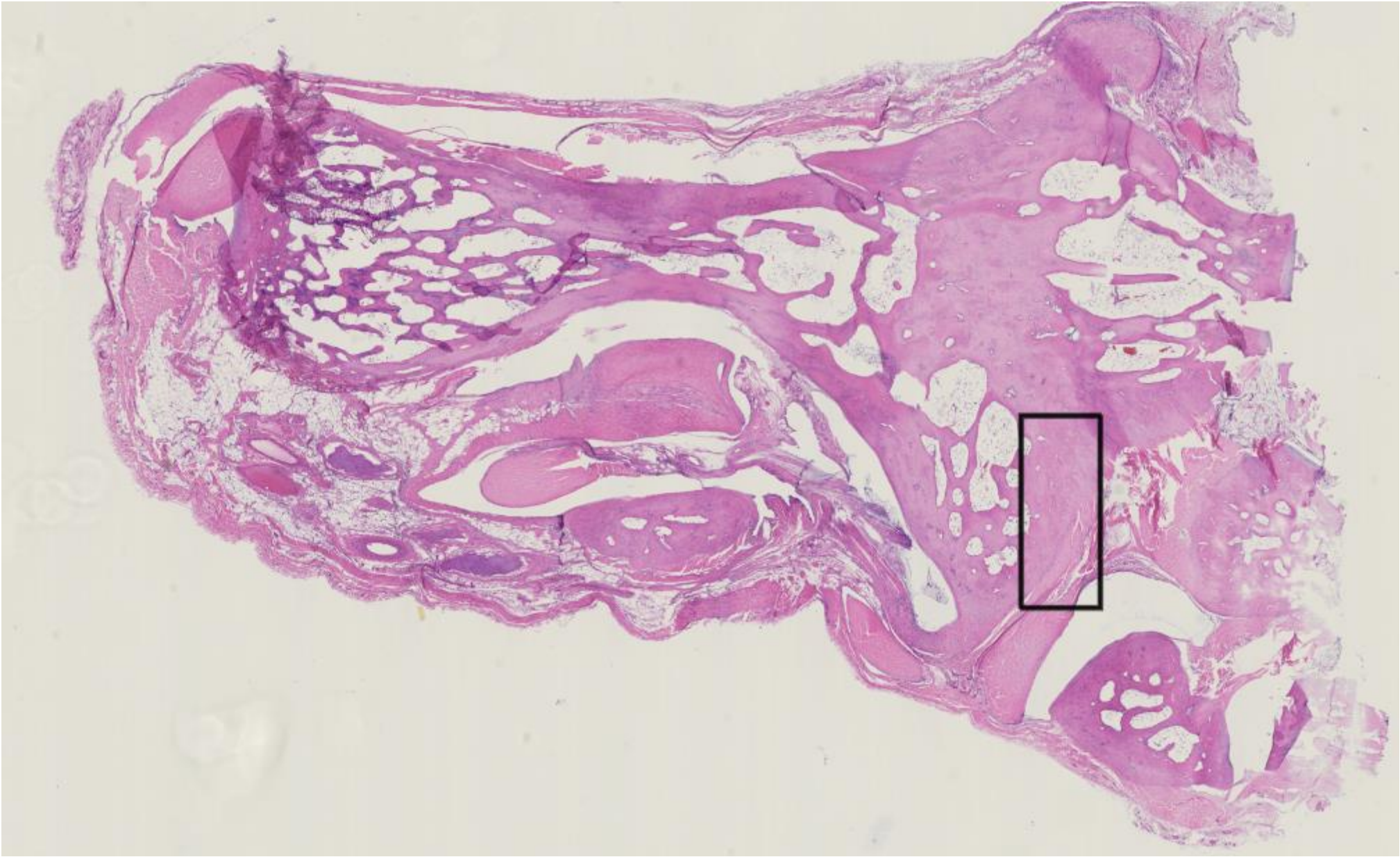

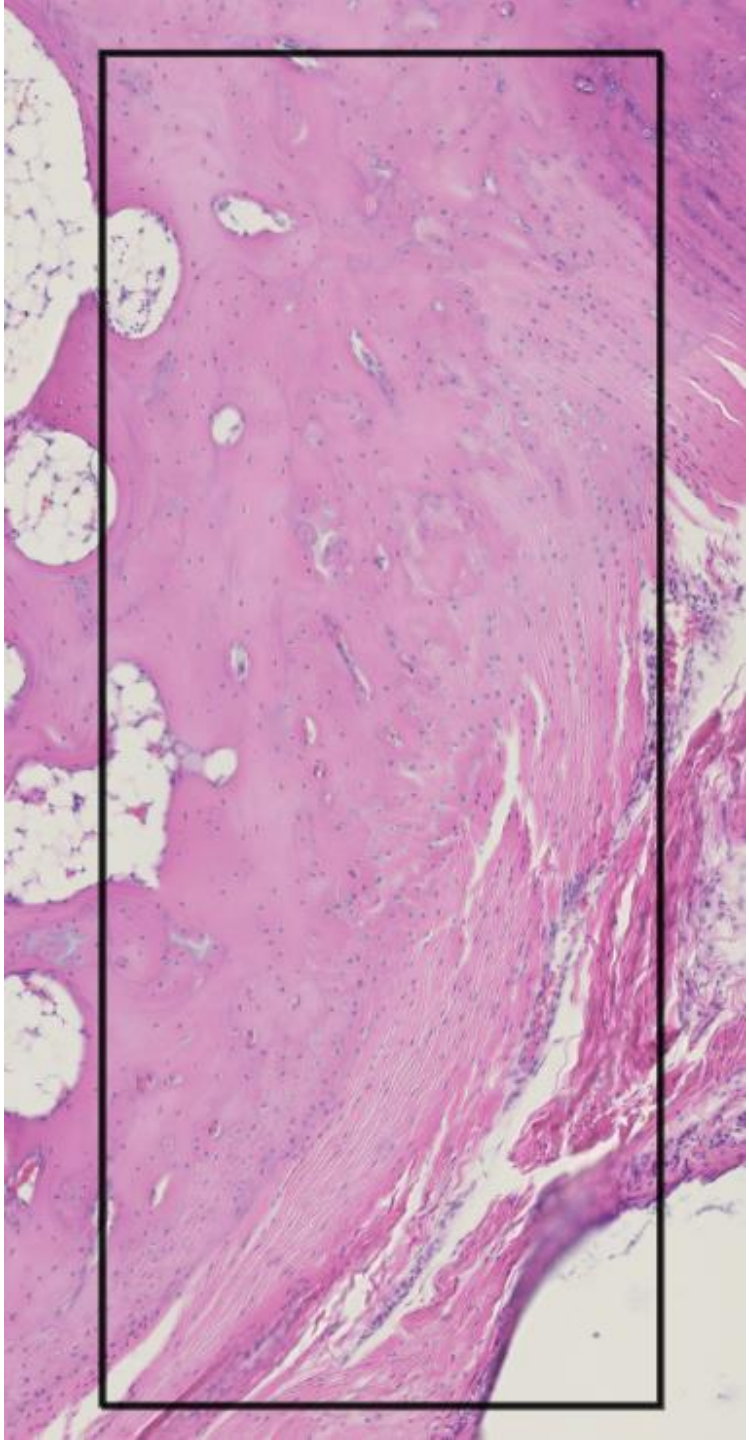

Gr NAF+
20/2
5

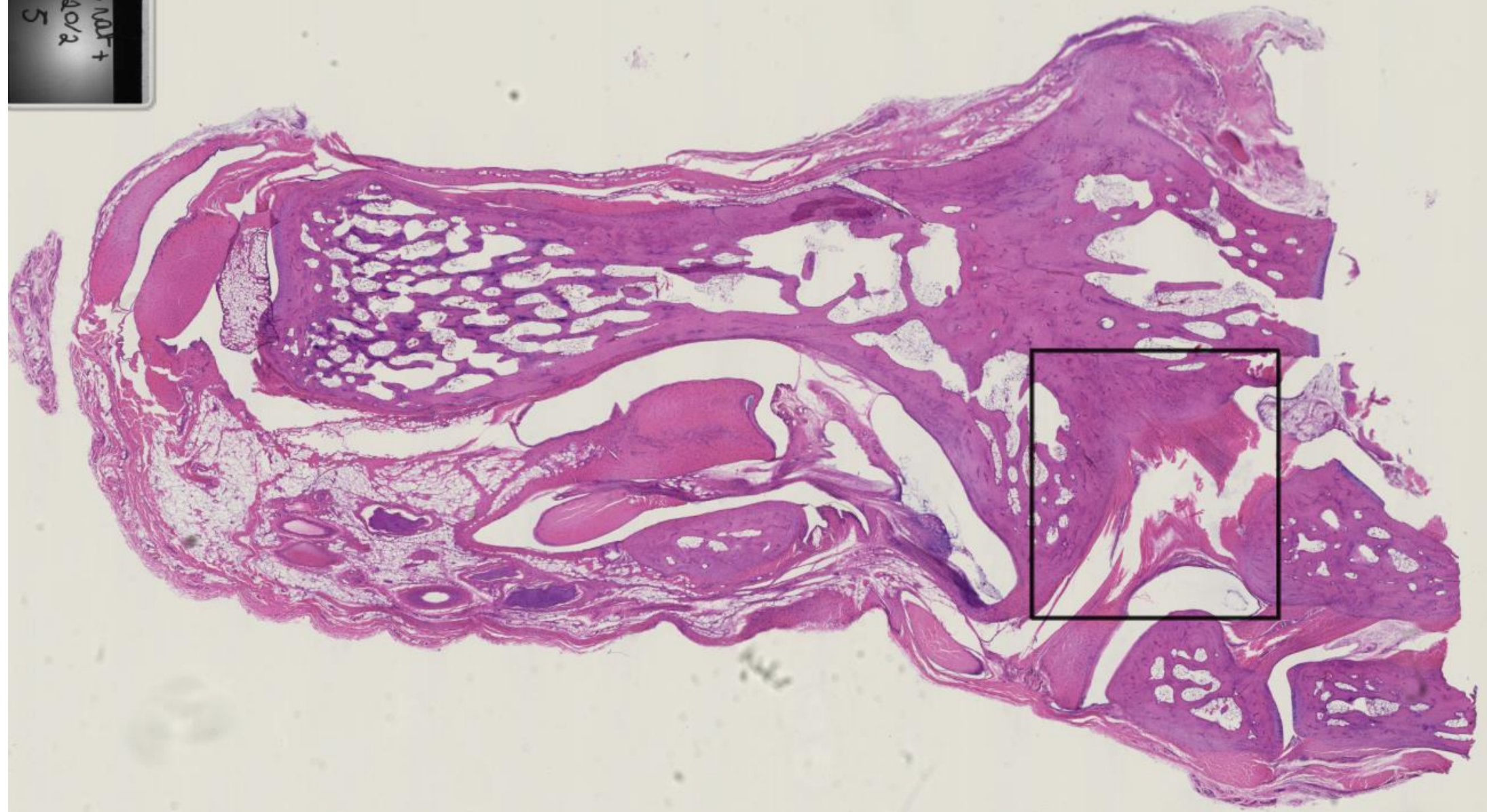

2,5 mm

N°5

N°7

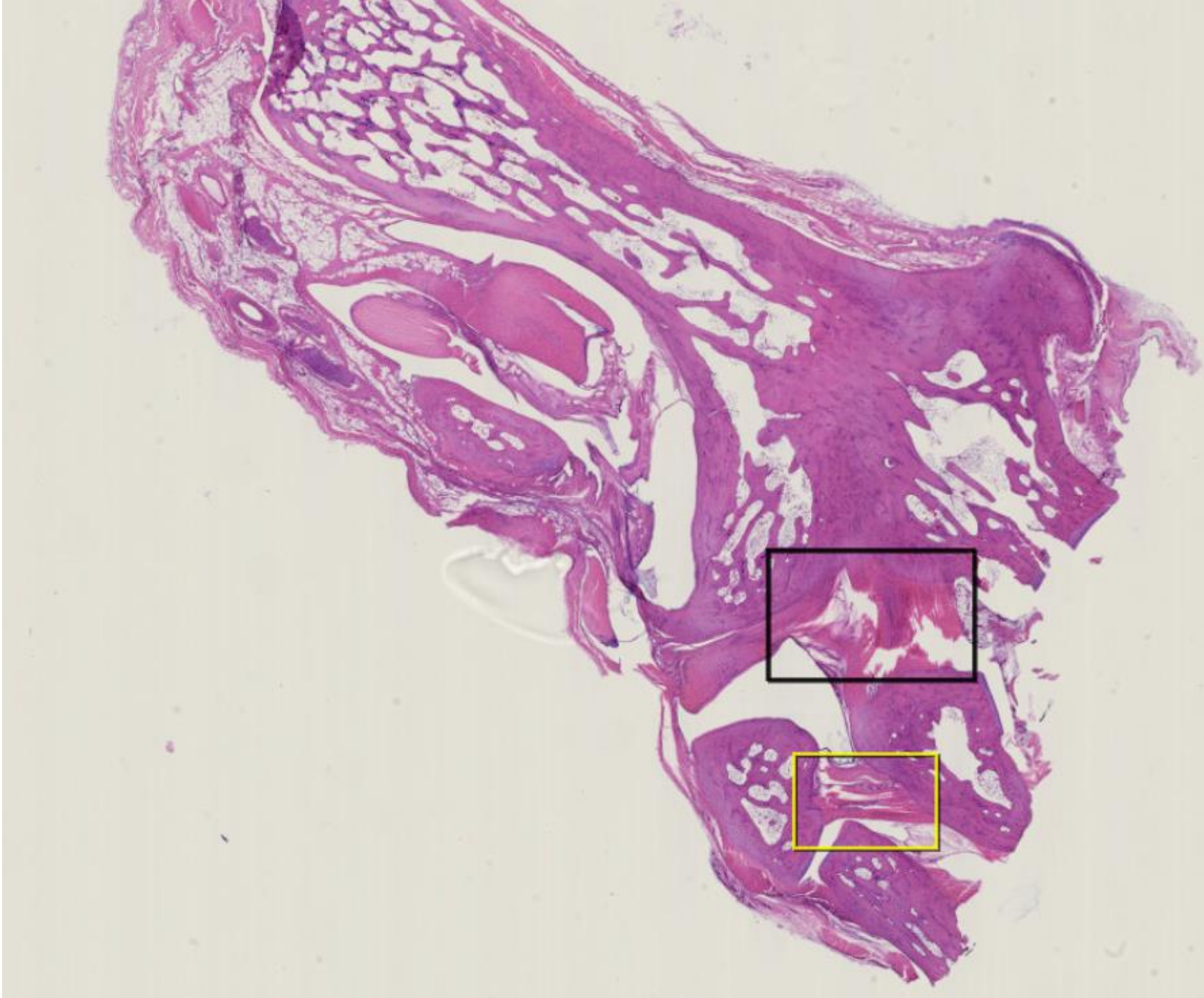

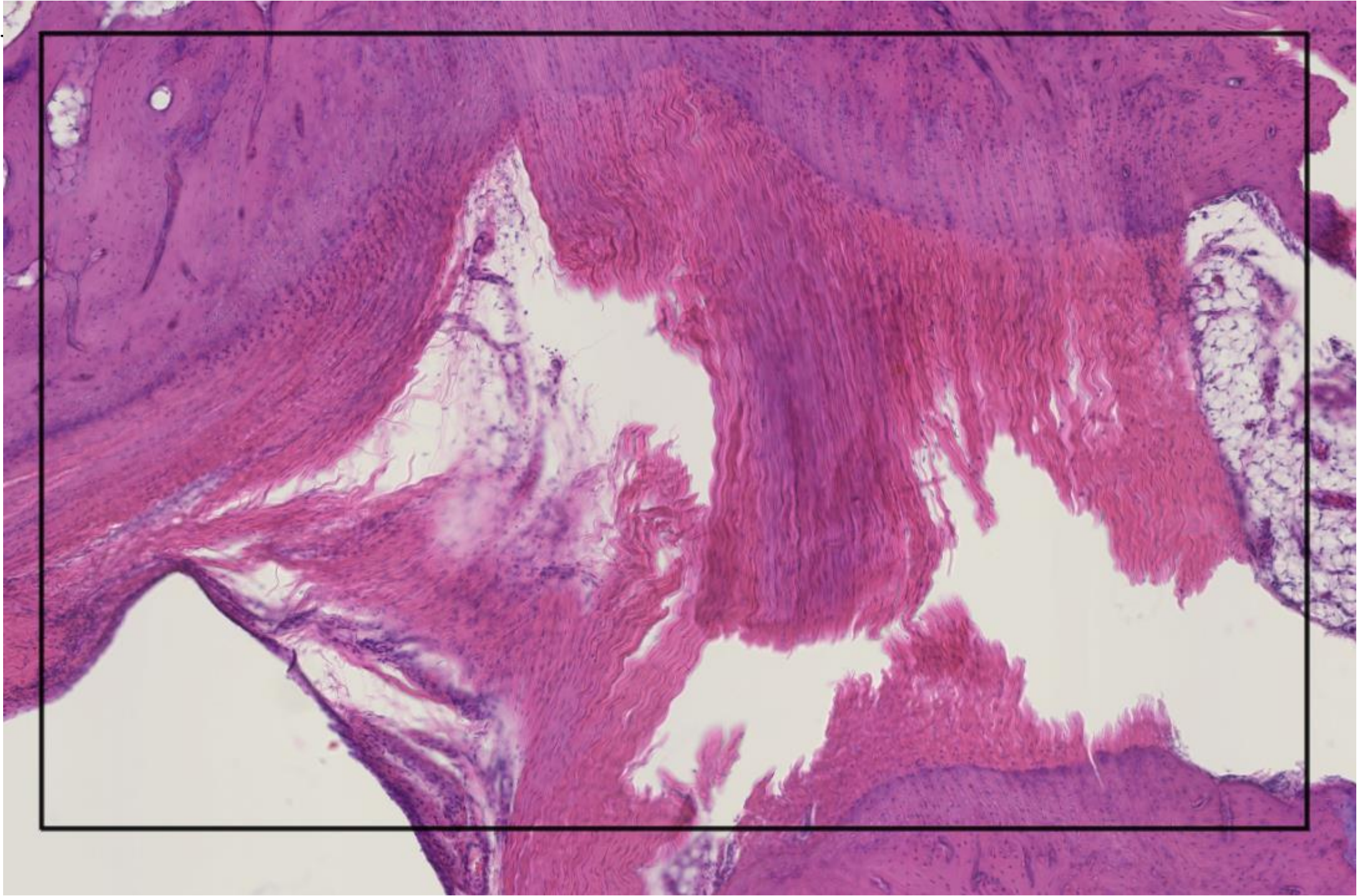

N°7

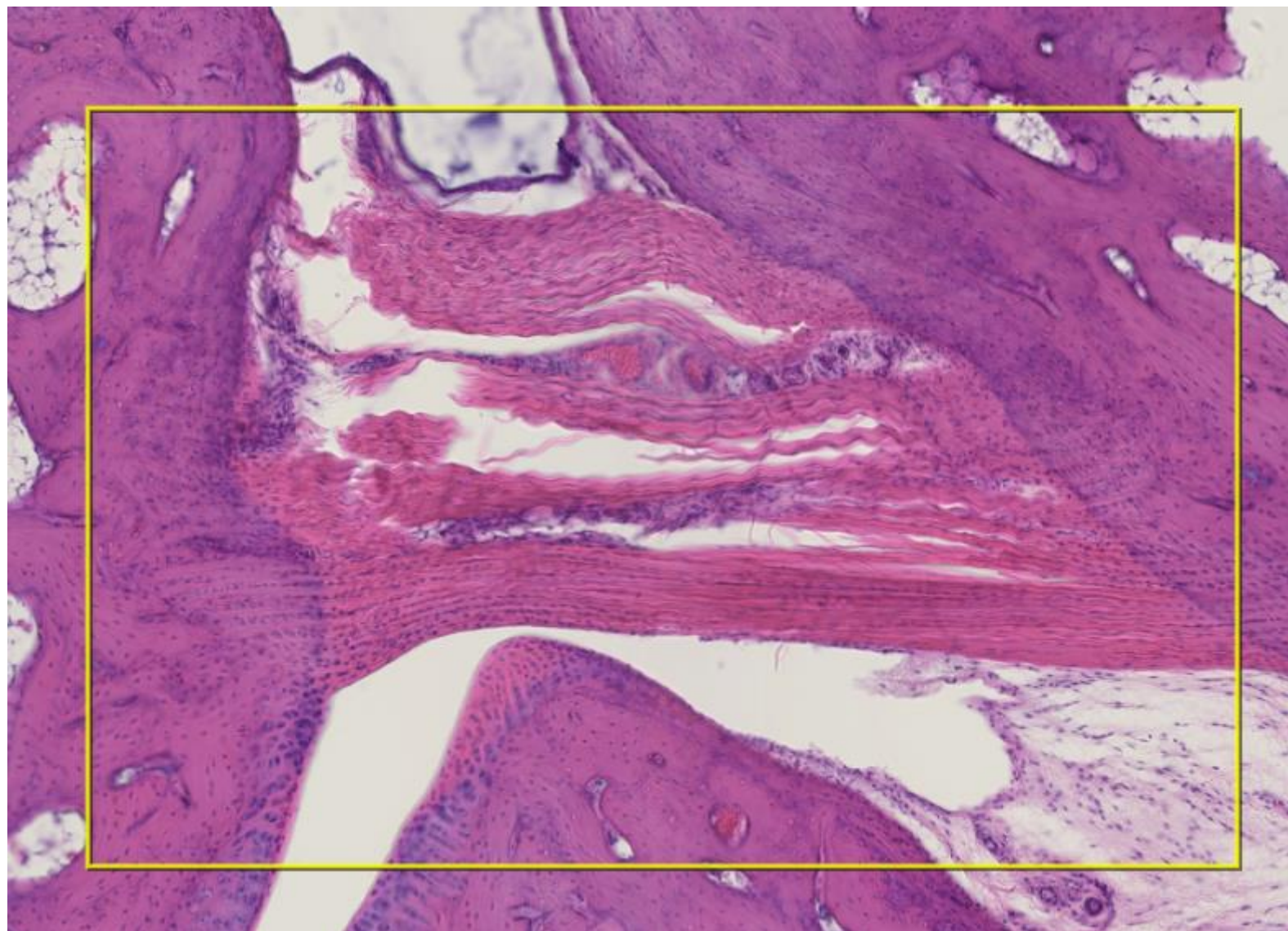

N°9

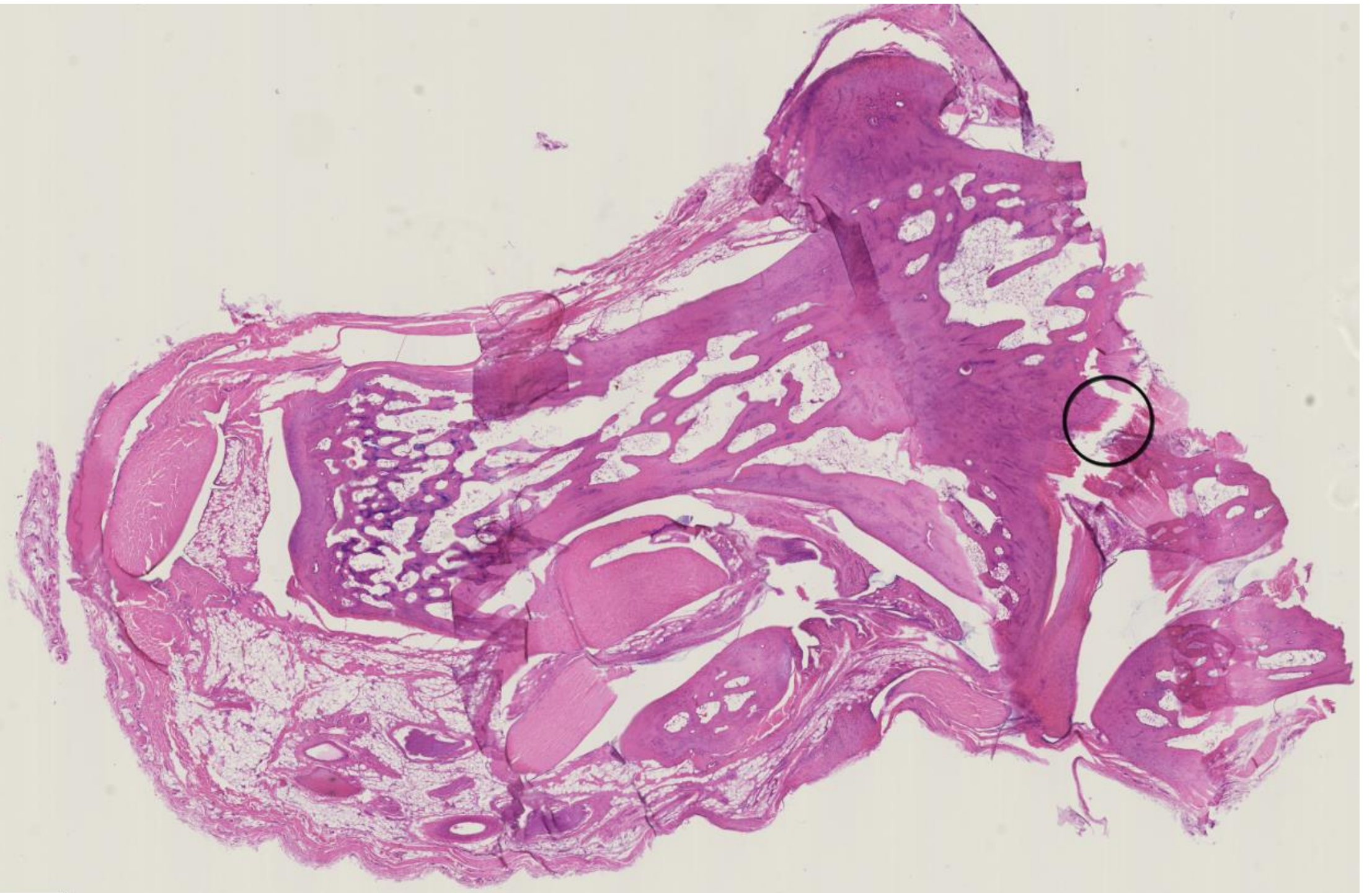

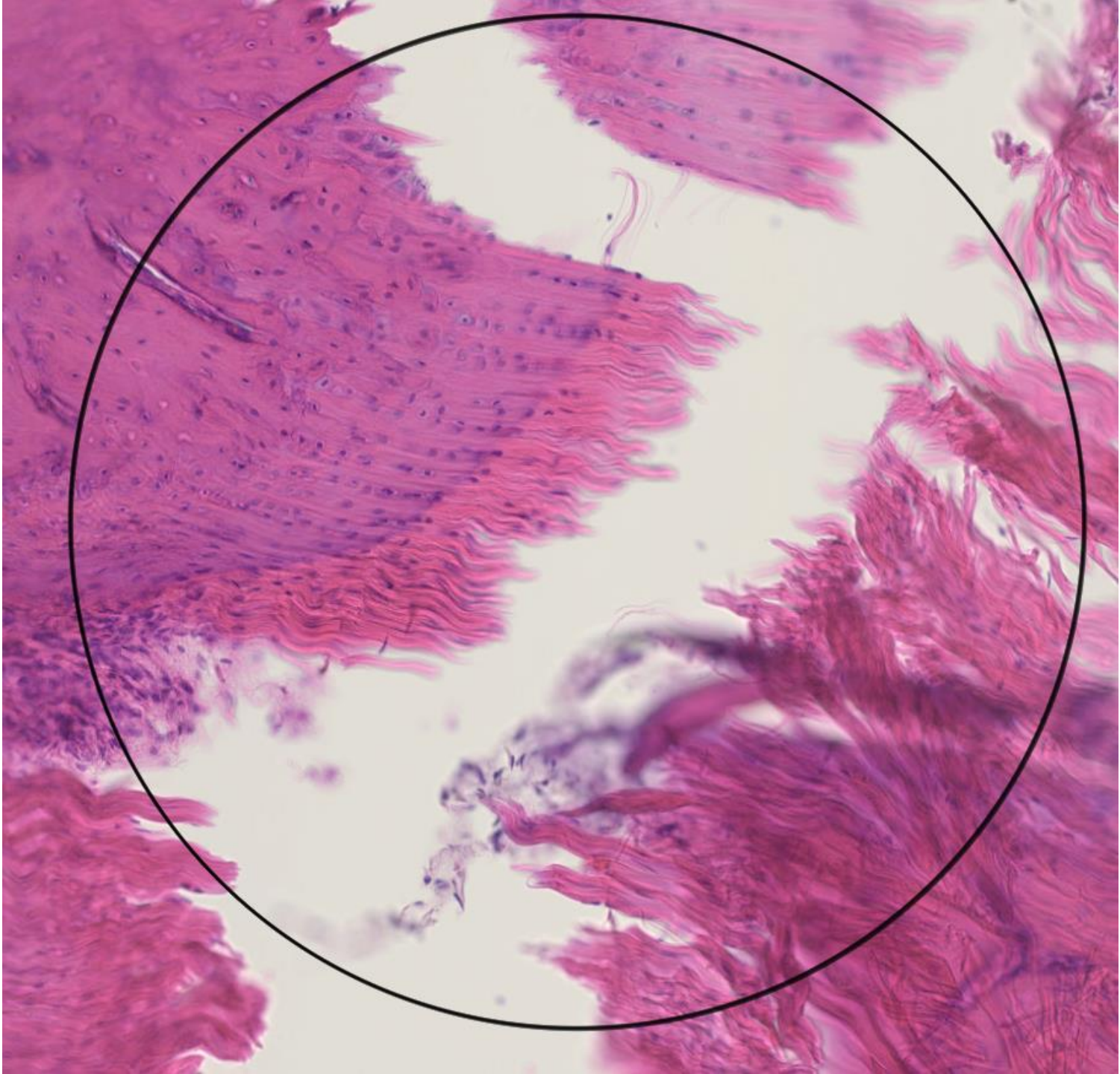

N°10



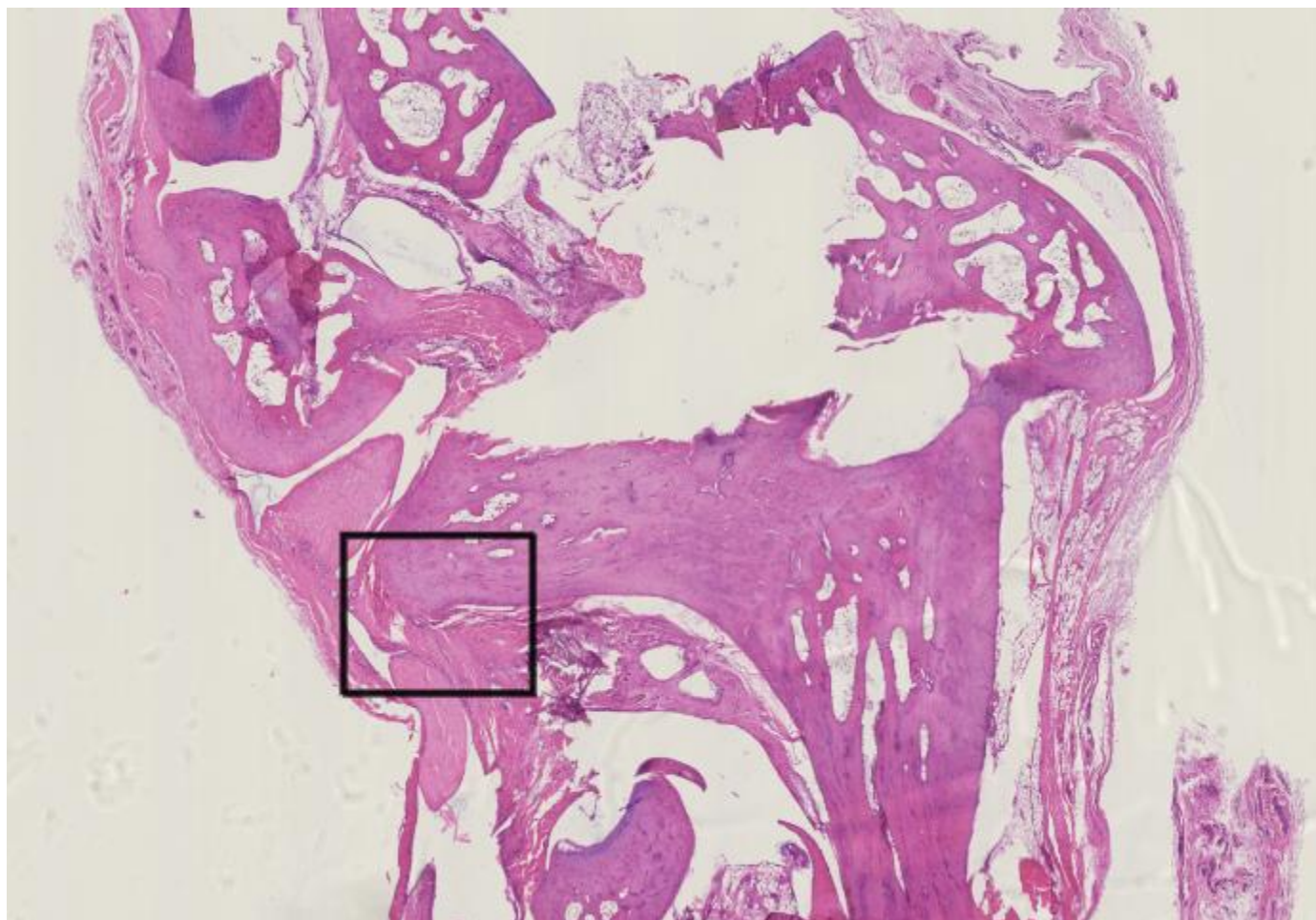

N°10



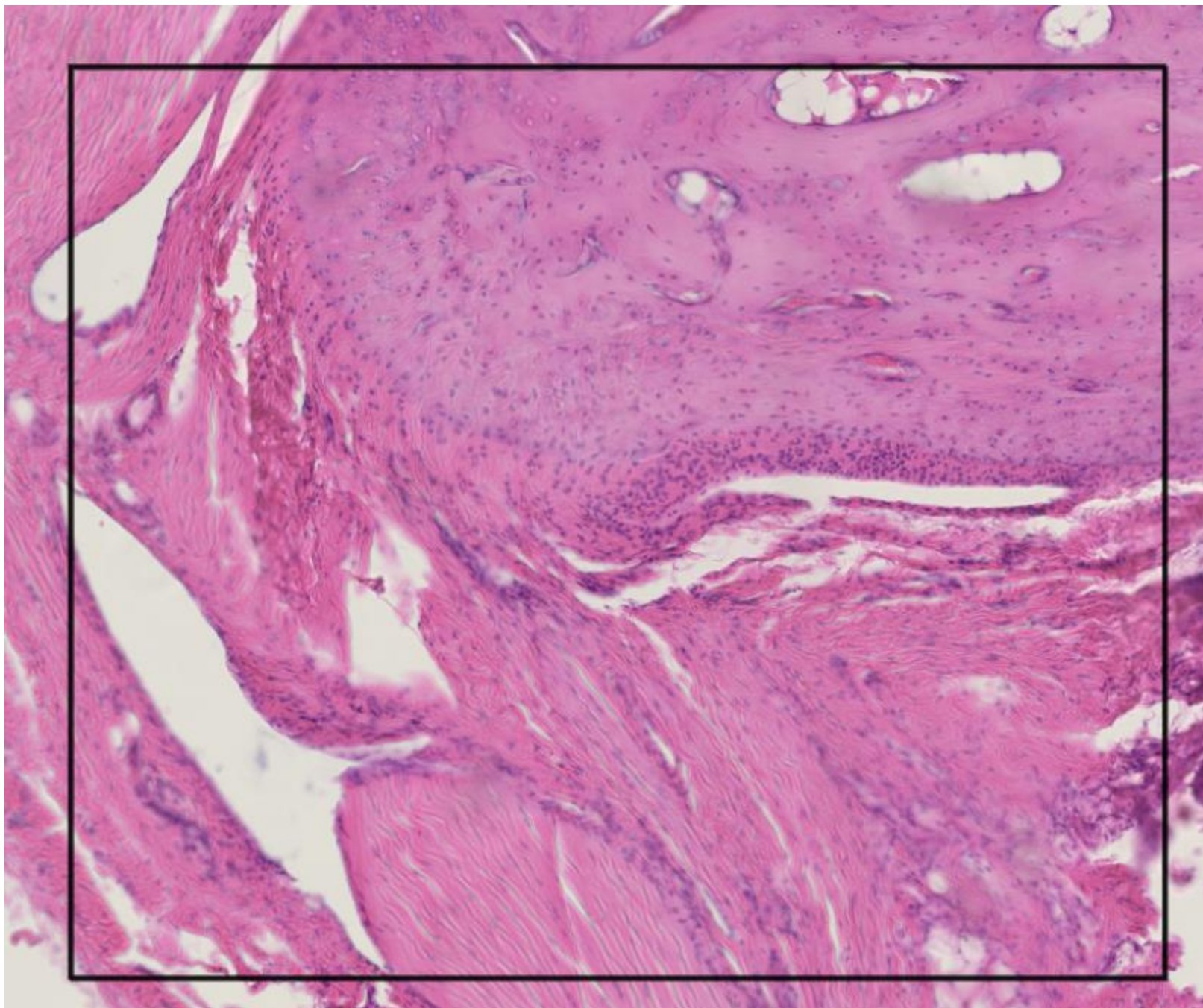

N°11

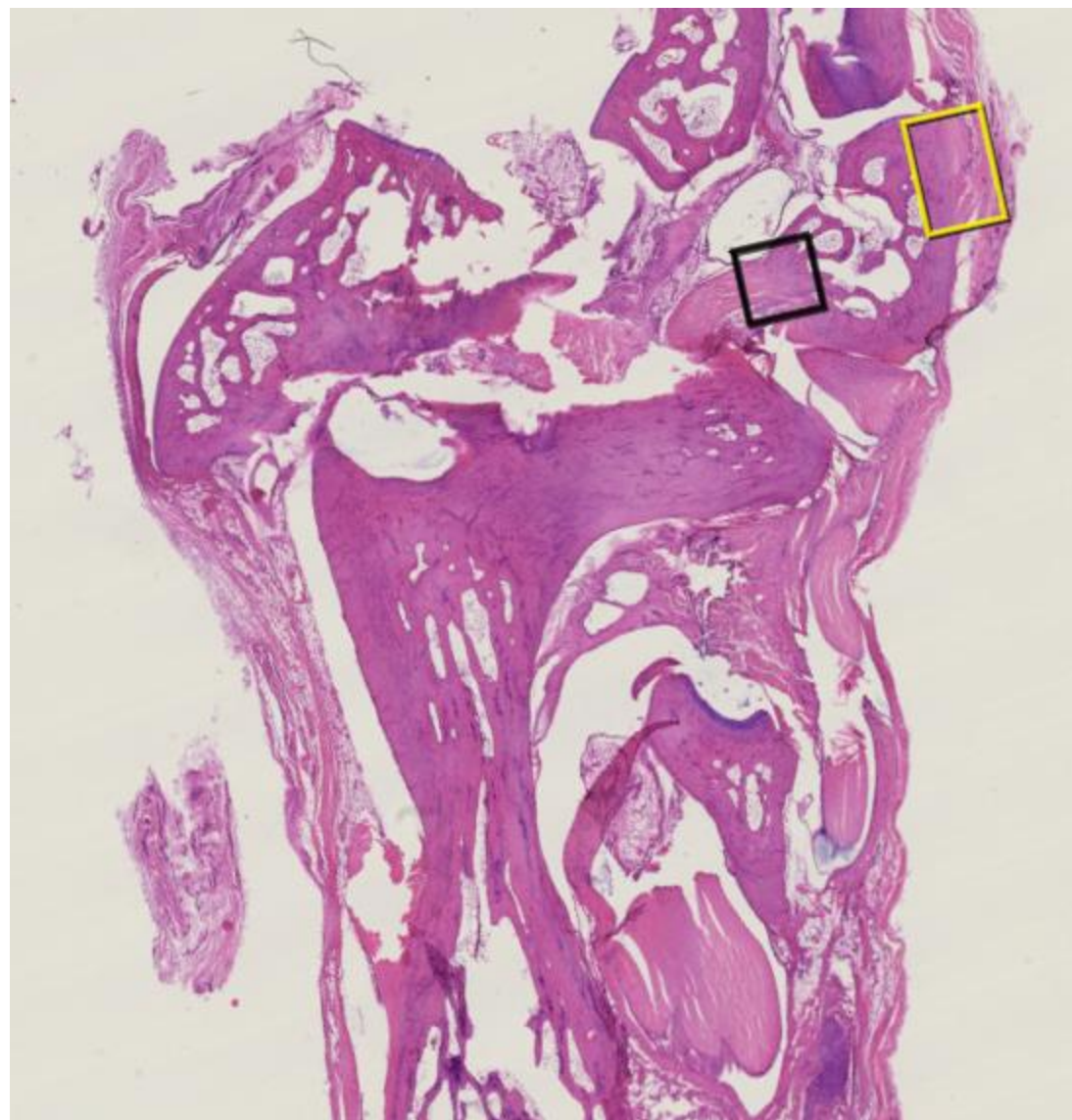

N°11



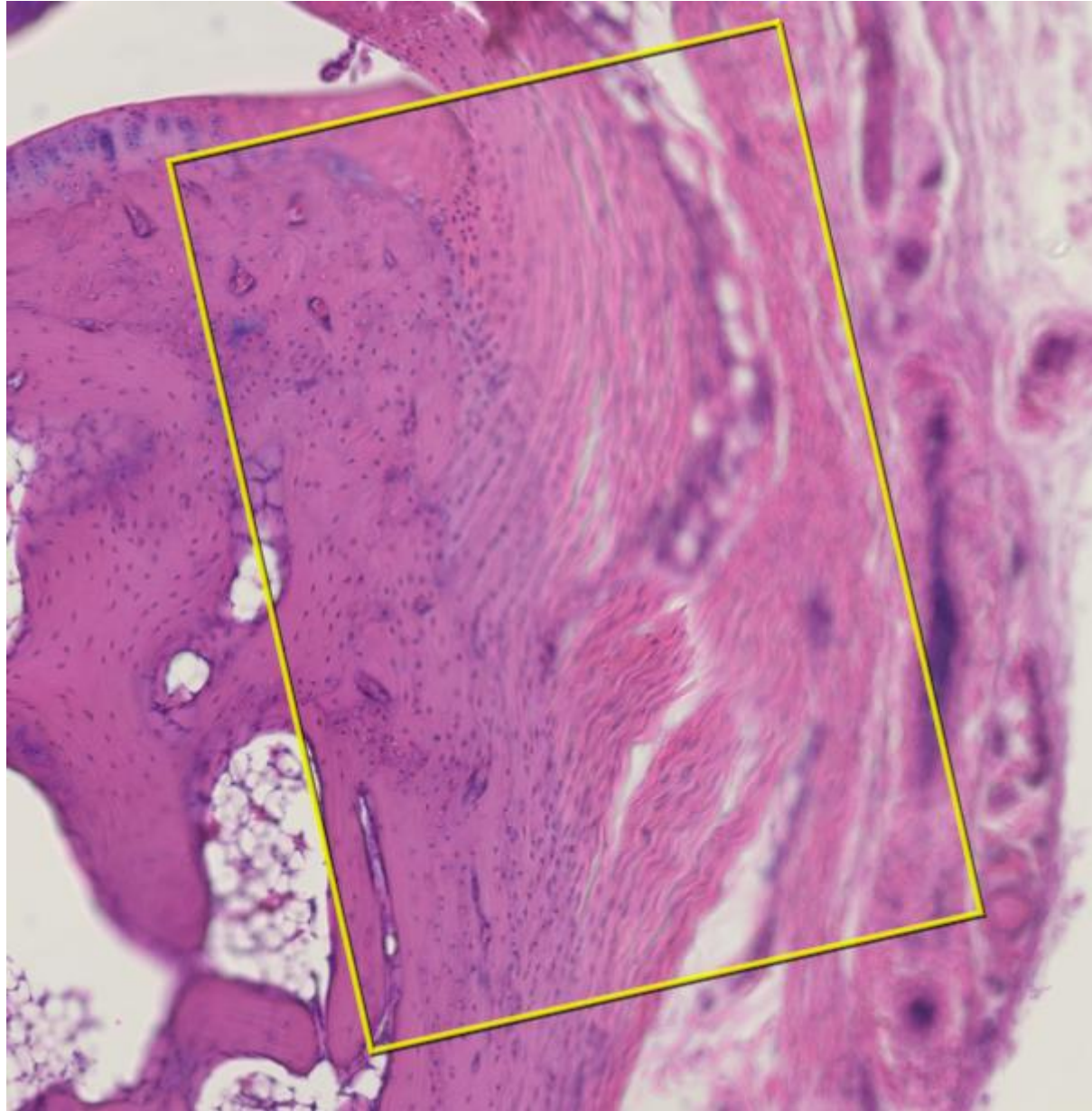

N°11







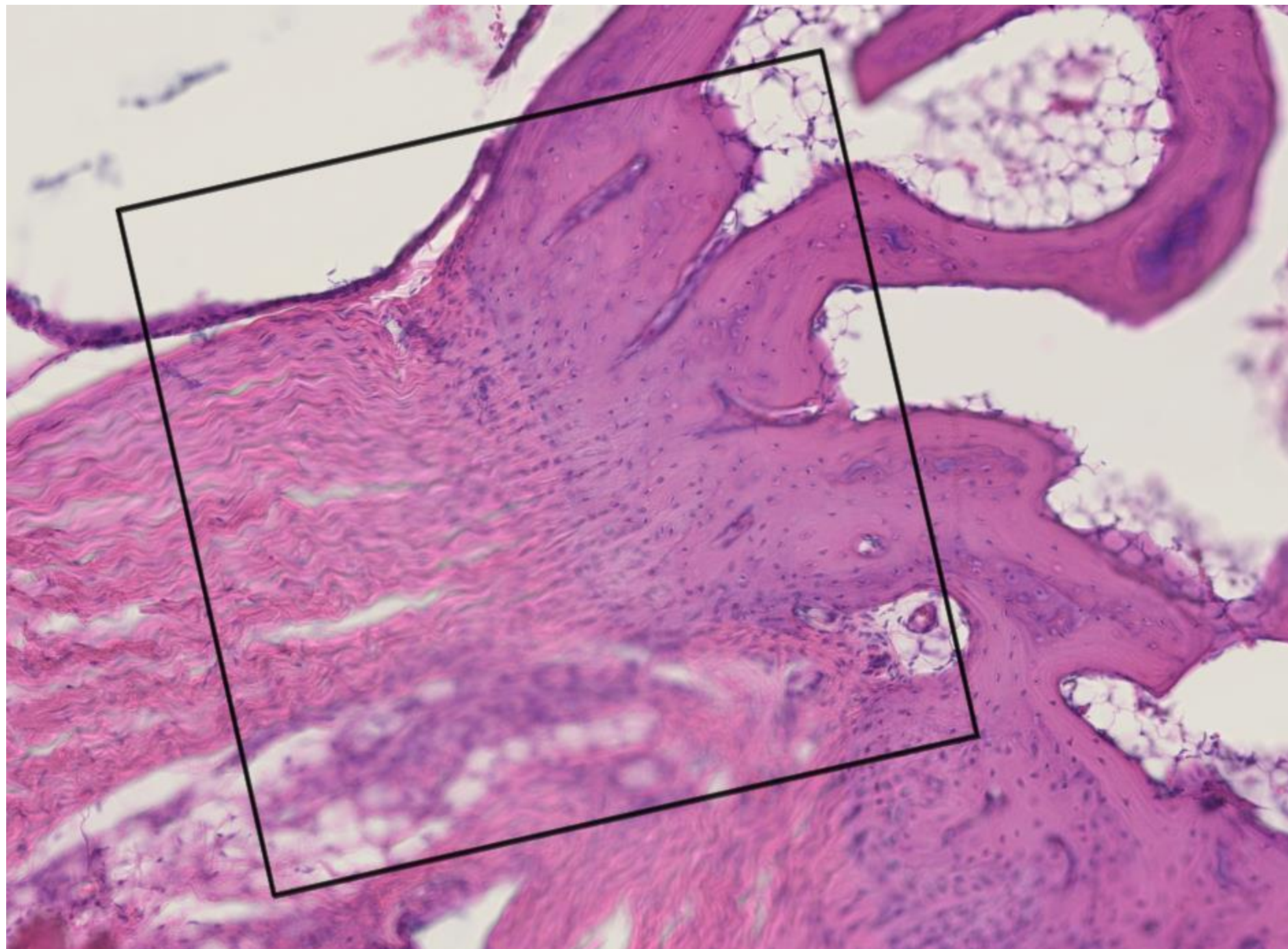

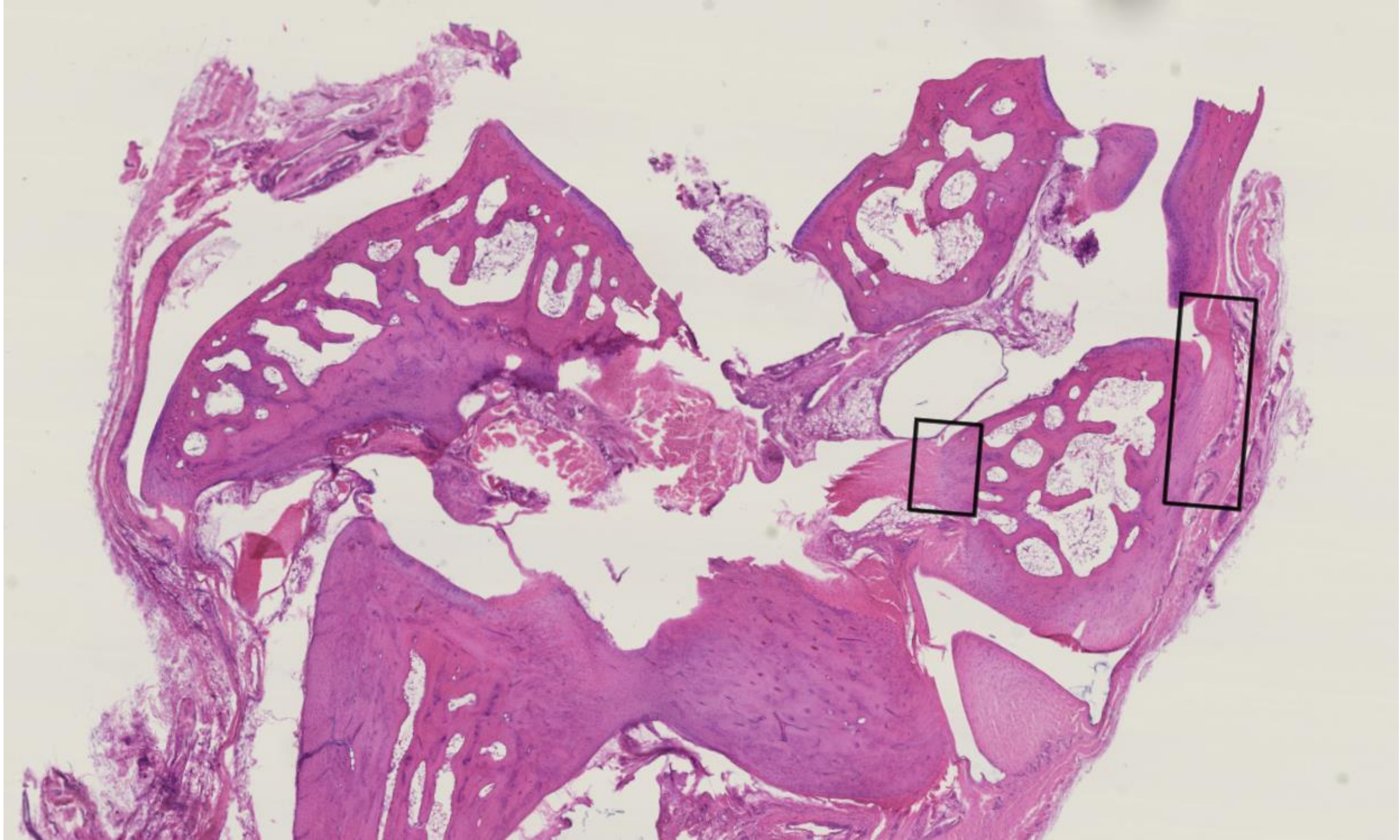

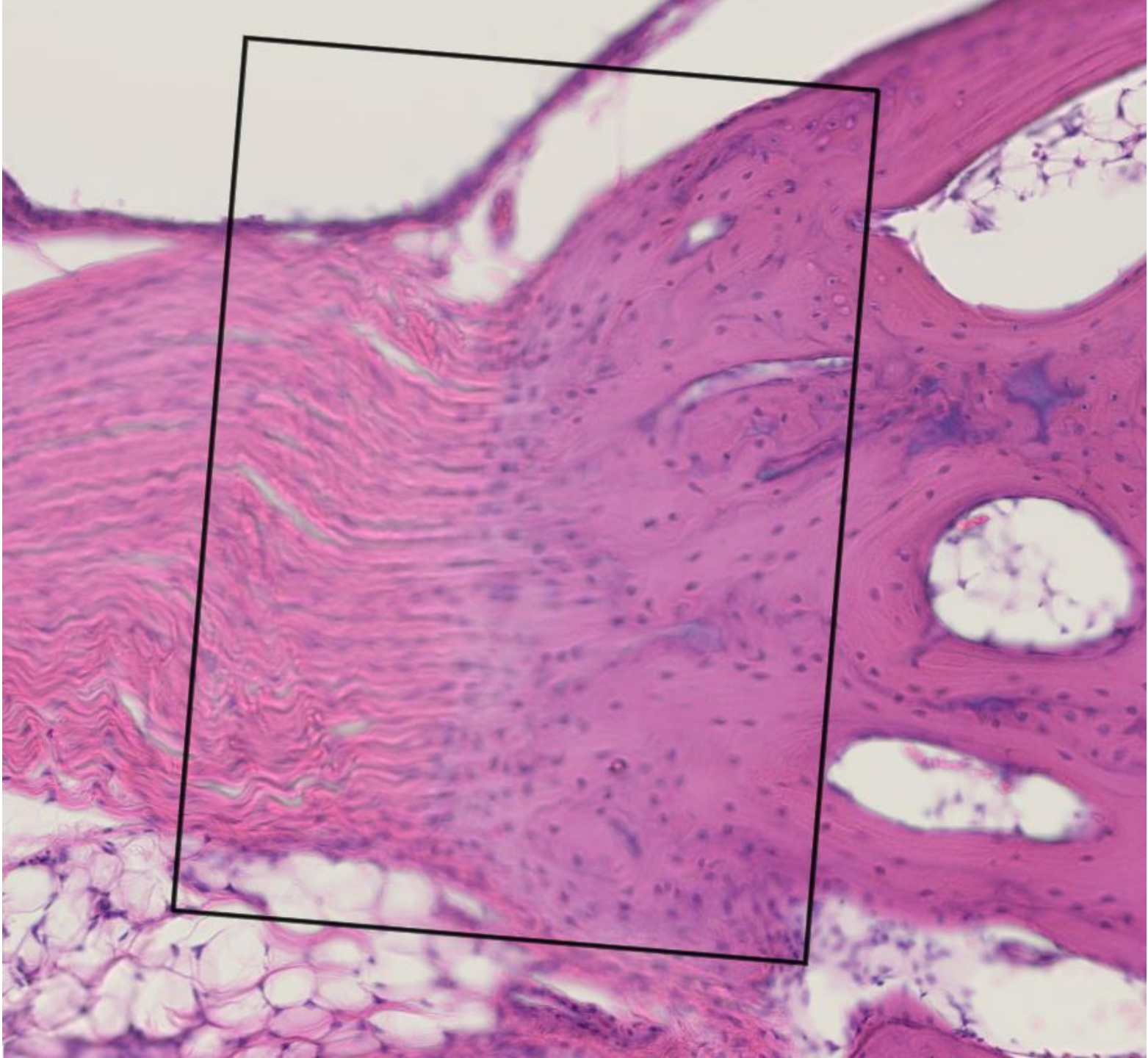

N°14

